# Condritti

—

## Guida alla dissezione

Corso di Anatomia comparata

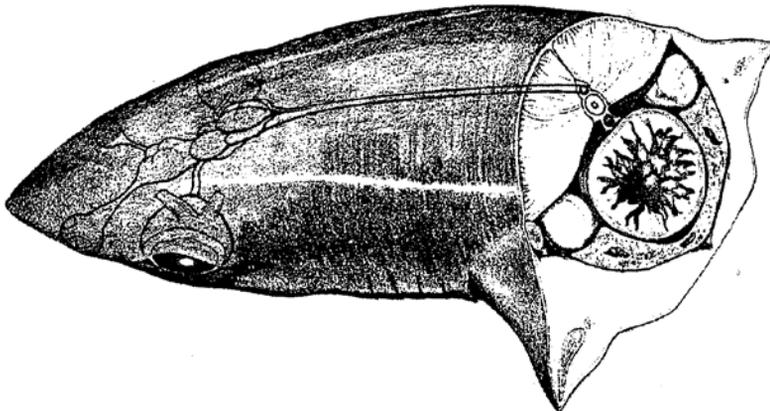

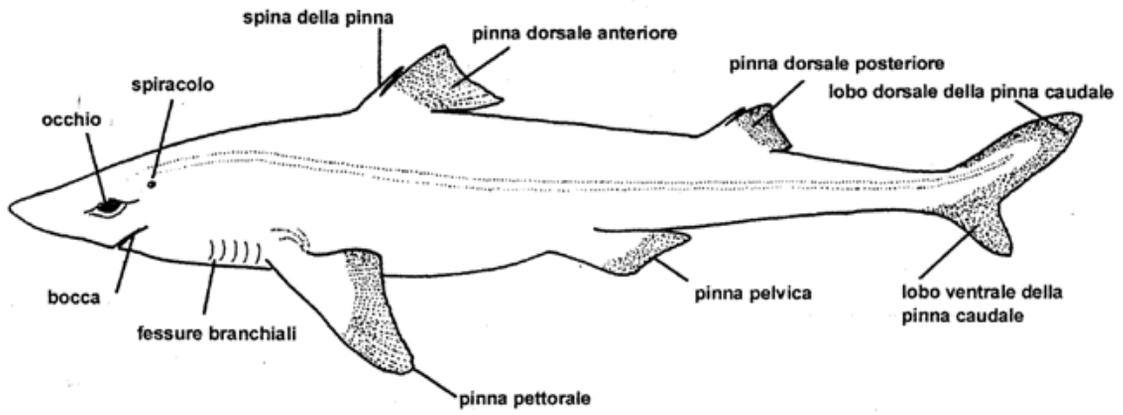

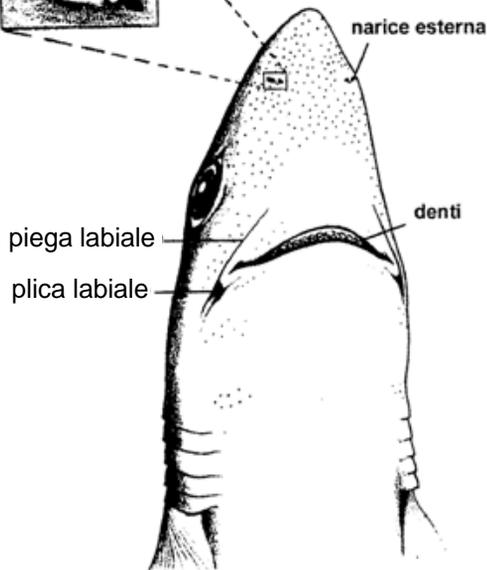

A. Testa (vista ventrale)

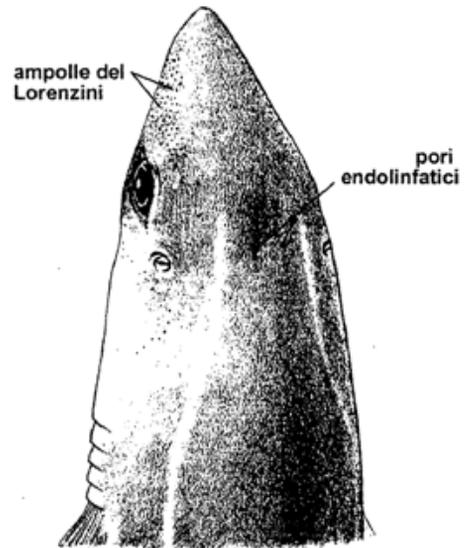

B. Testa (vista dorsale)

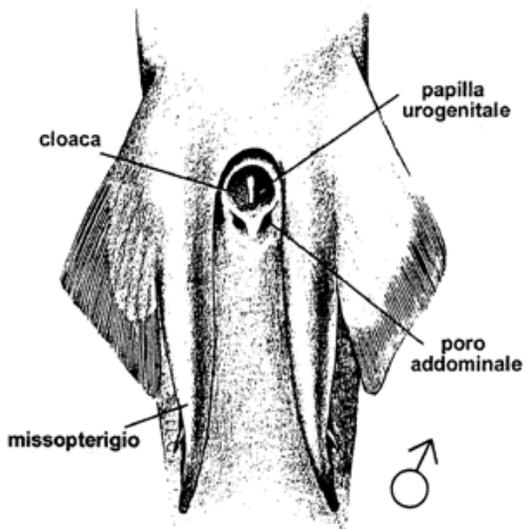

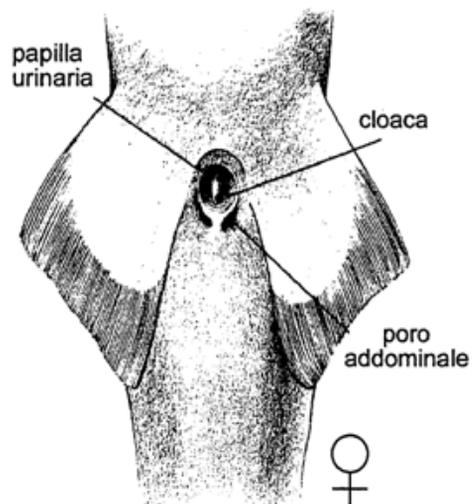

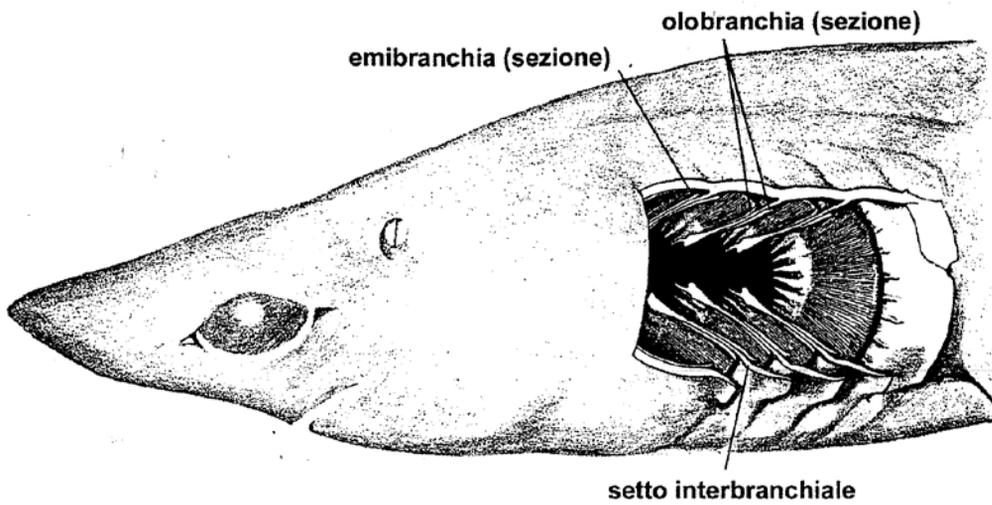

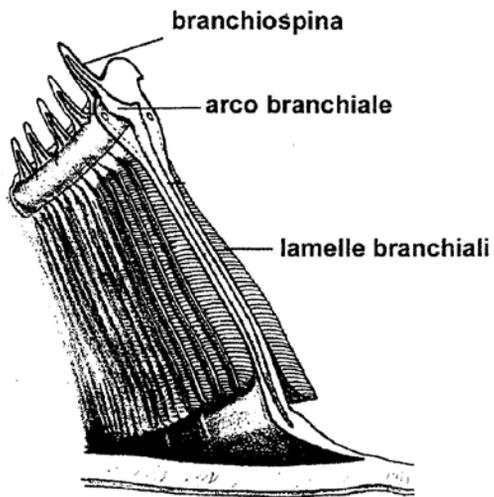

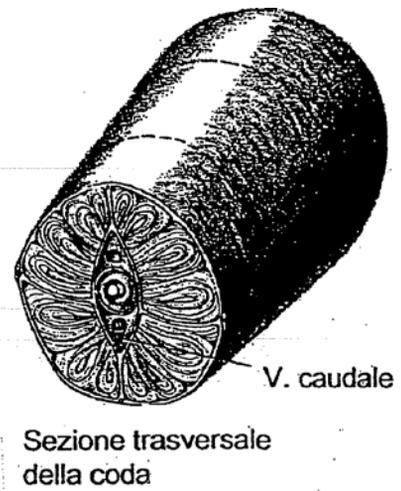

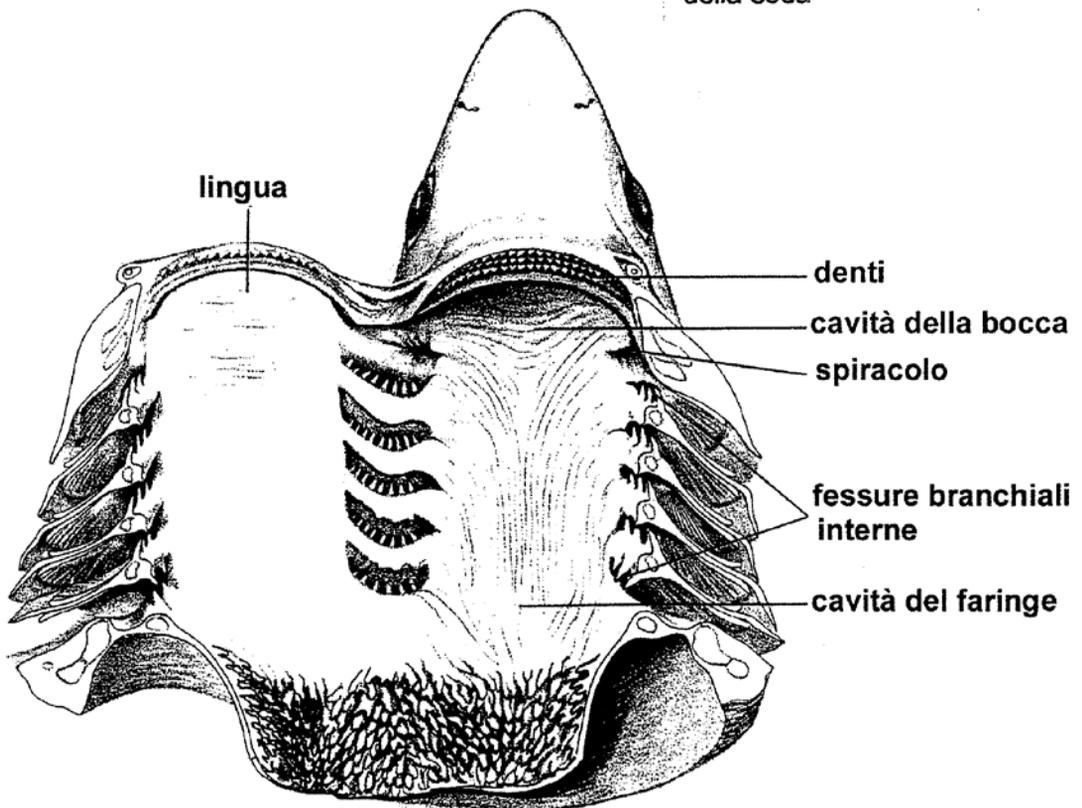

# Sistema scheletrico



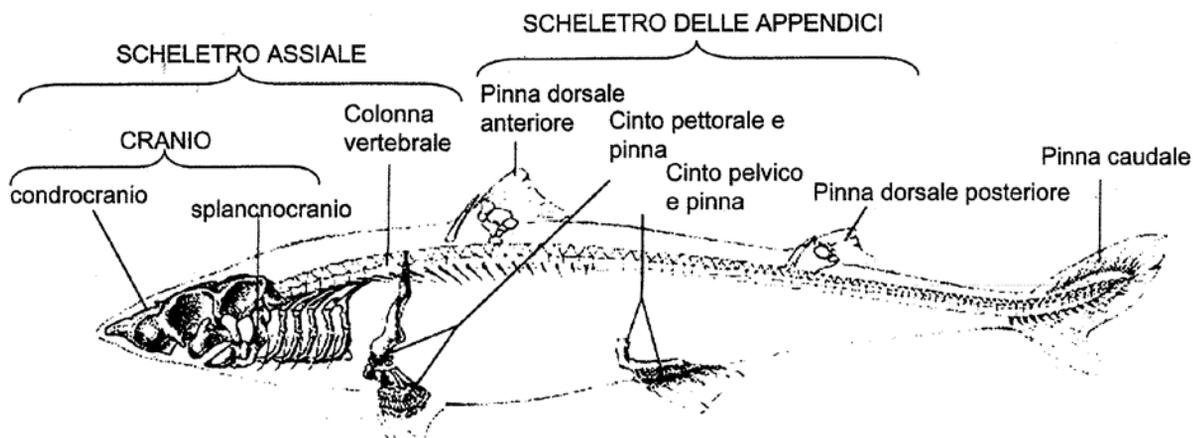

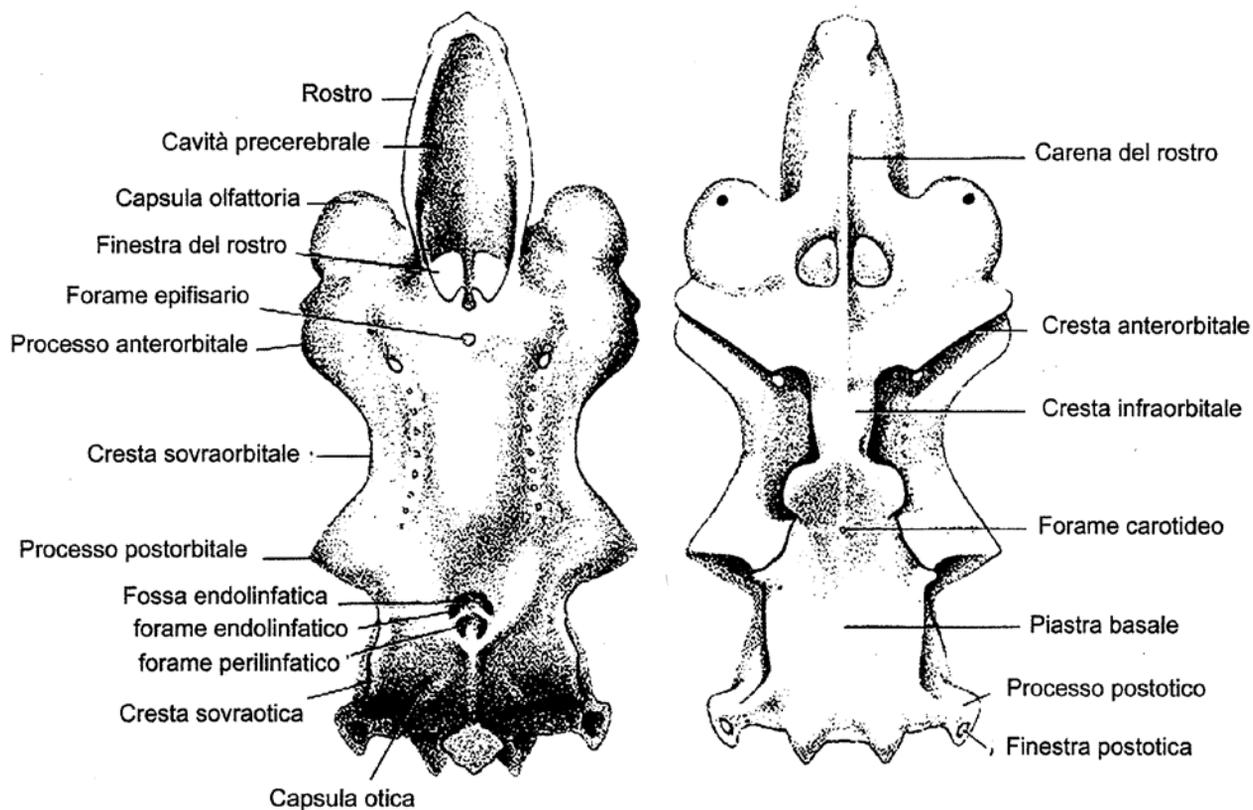

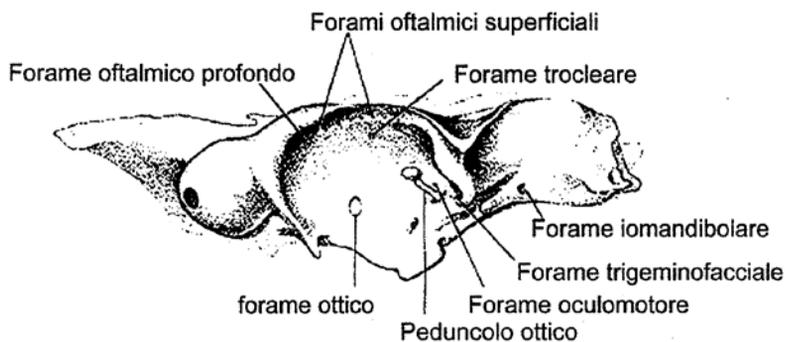

# condrocranio e splanchnocranio



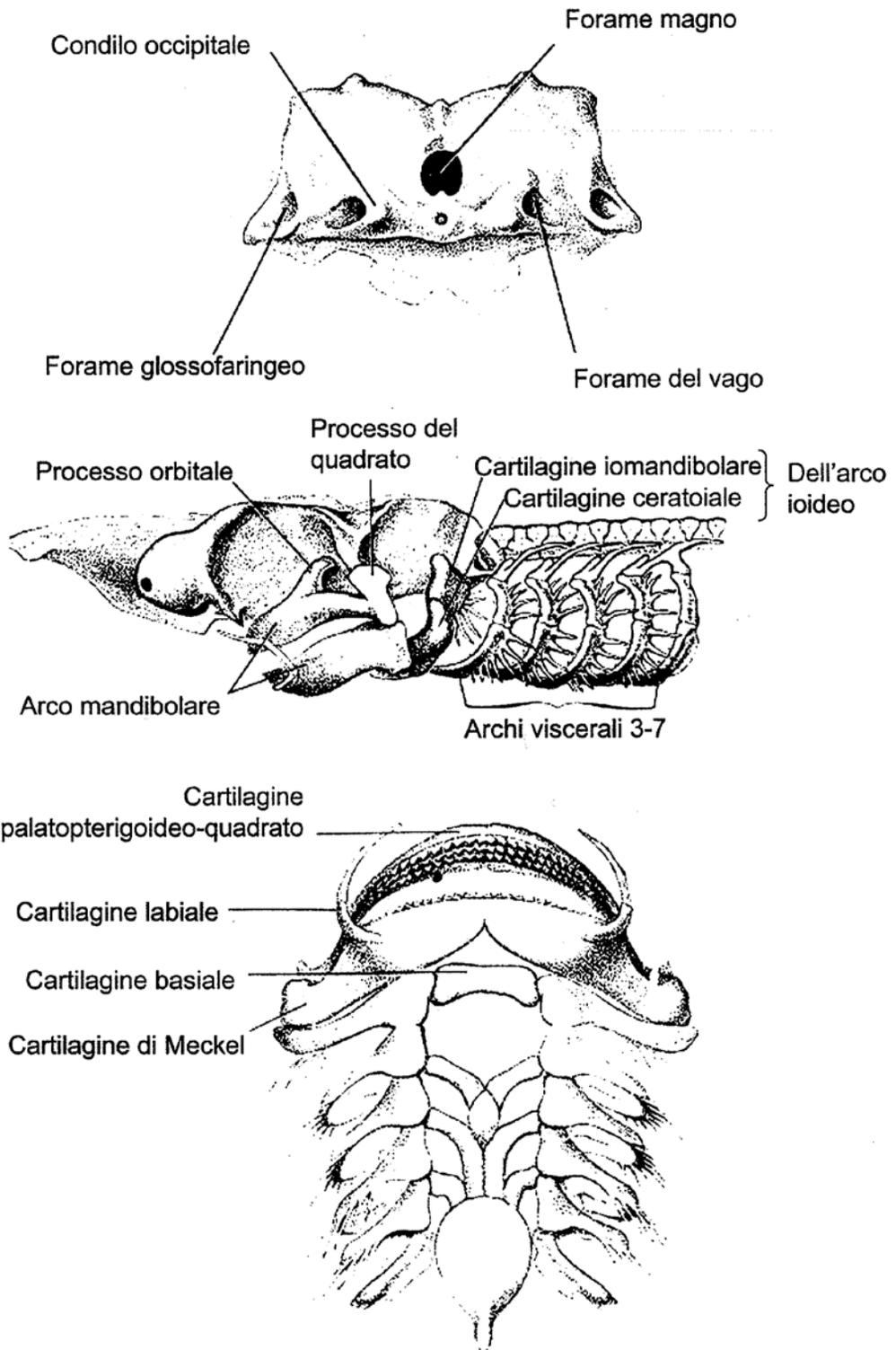

# Apparato digerente

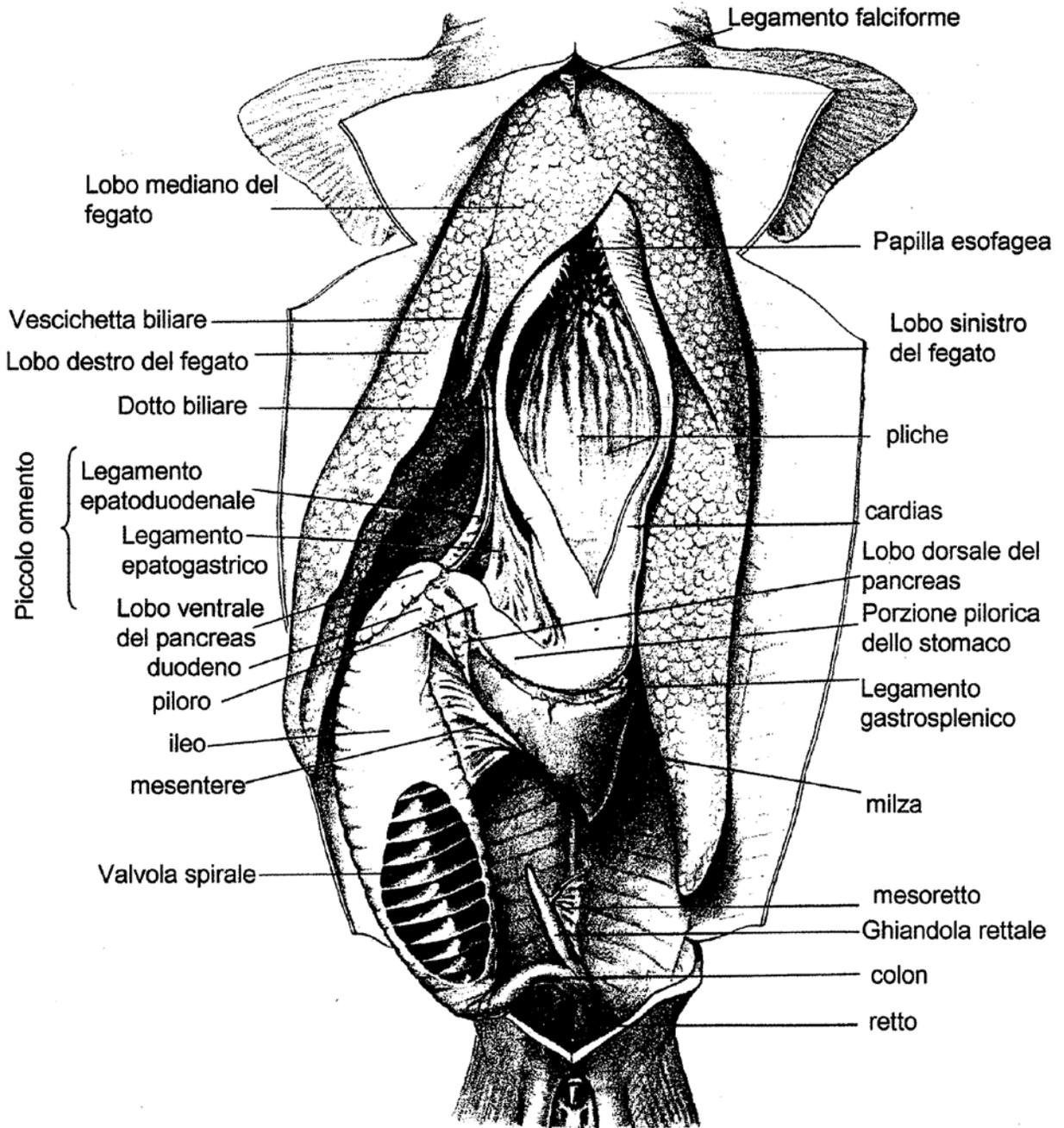

# Arterie della regione cefalica e cuore



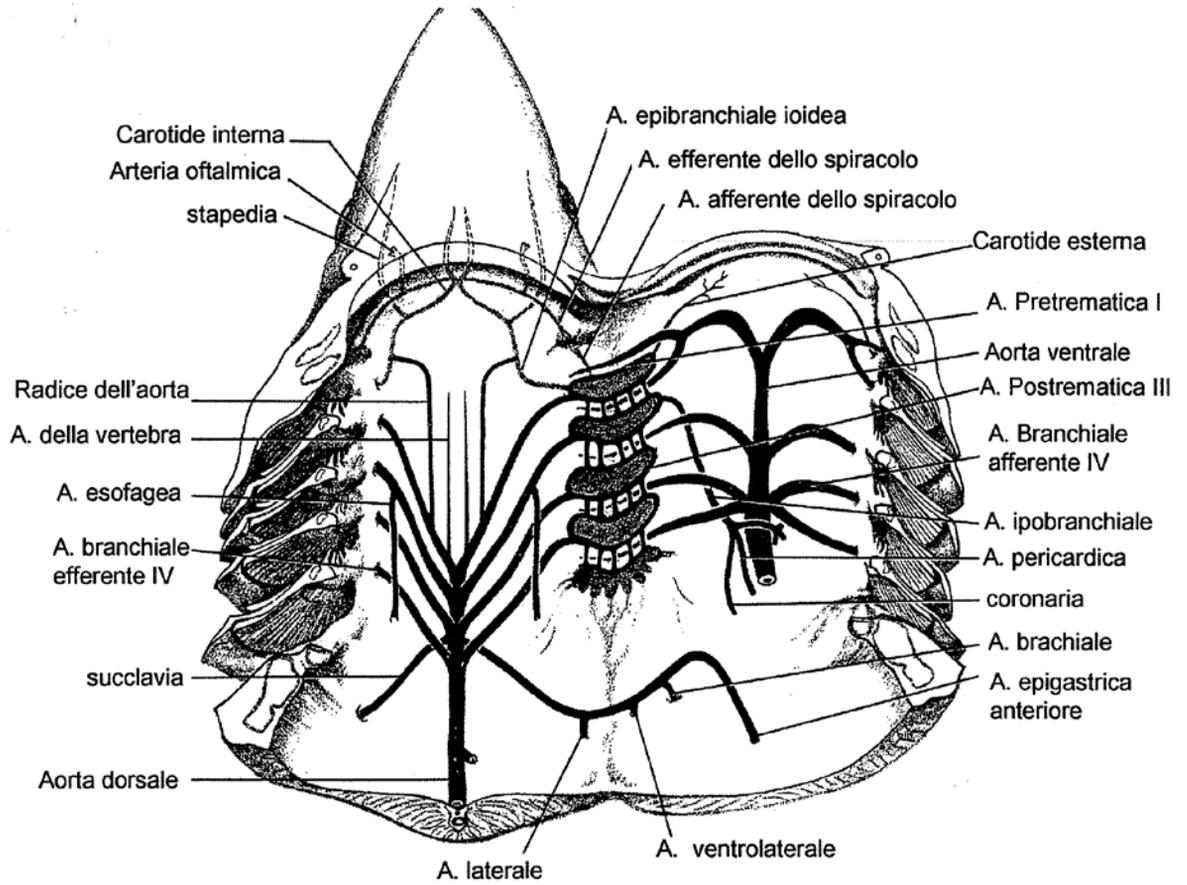

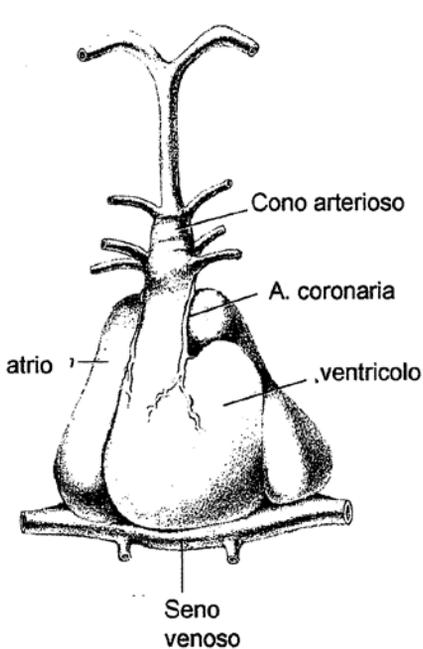

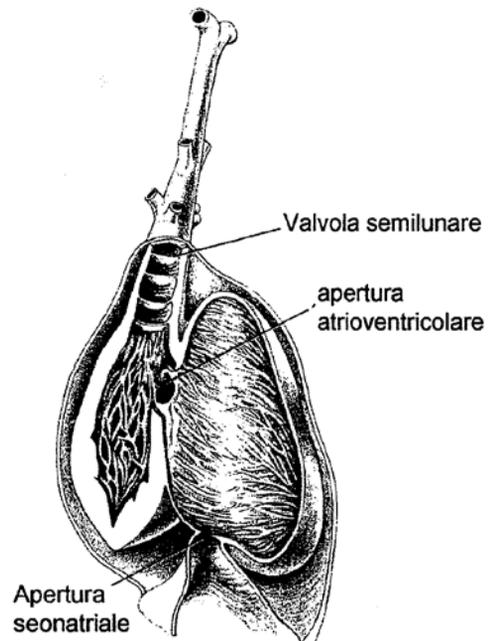

# Sistema urogenitale

IMMATURO | ADULTO    IMMATURO |    ADULTO



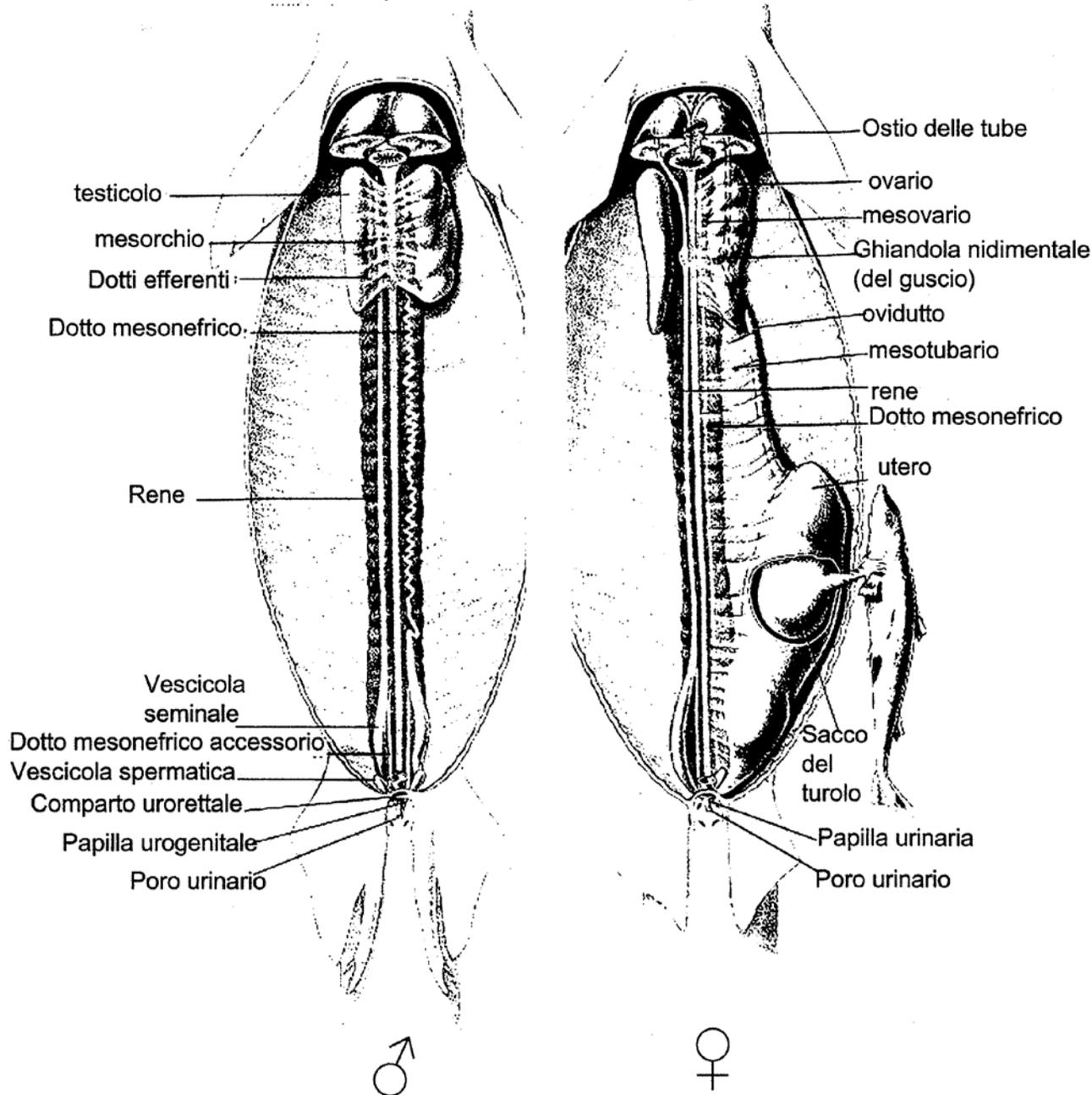

# Sistema nervoso

## Vista dorsale

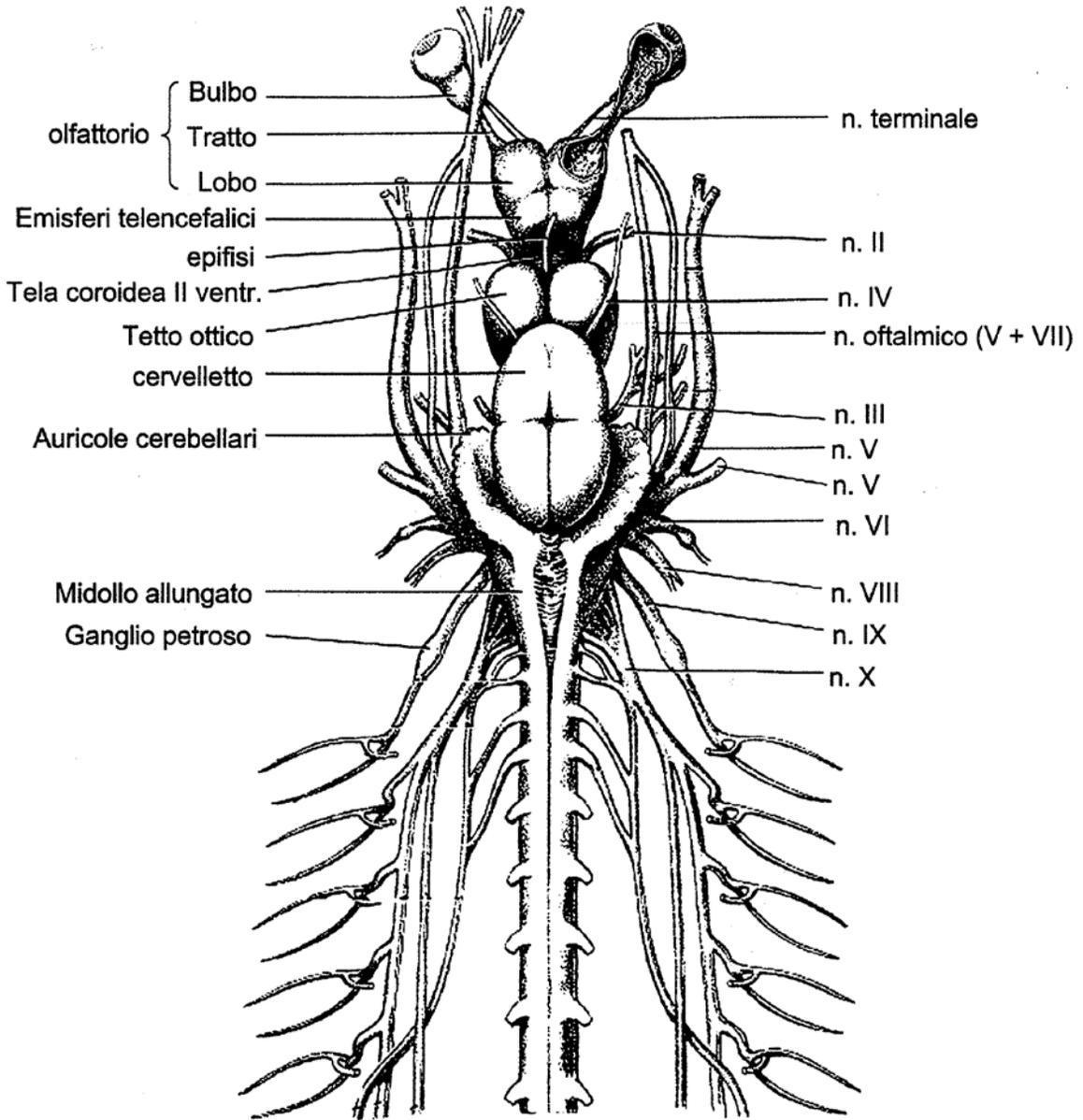

# Sistema nervoso

## Vista ventrale



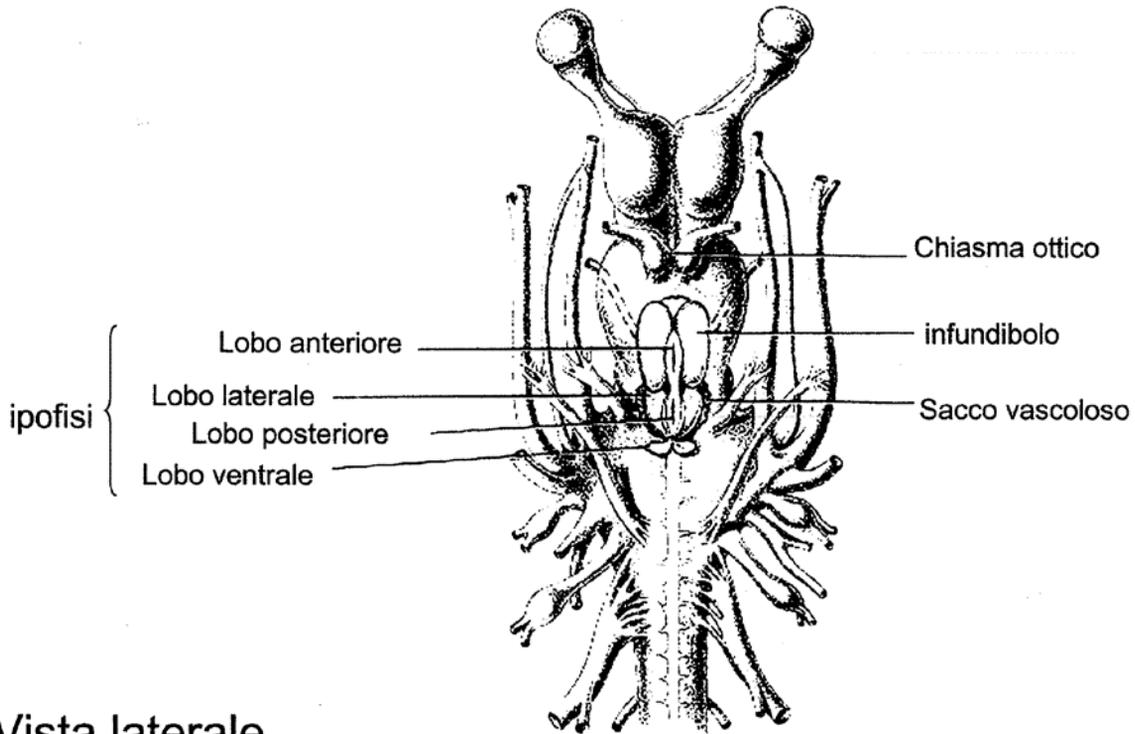

## Vista laterale



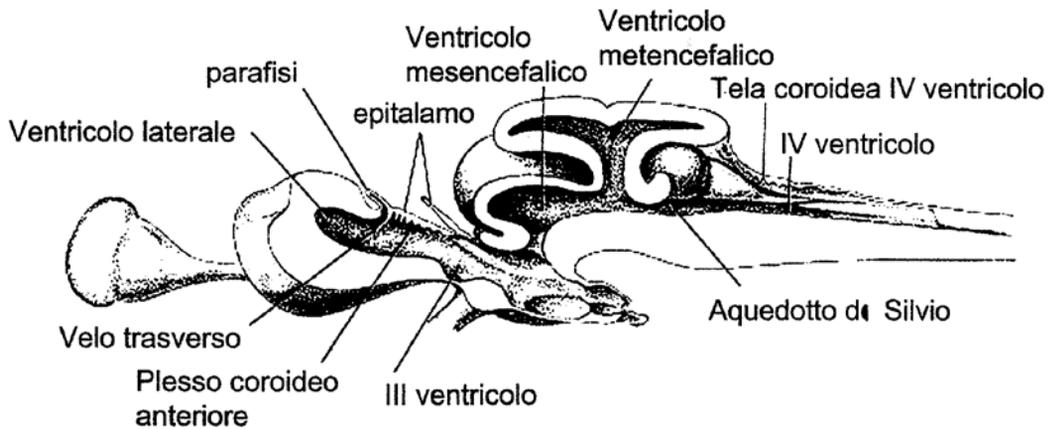

# SQUALO femmina

cuore  
(setto trasverso,  
cavità pericardica)

cistifellea

fegato

uova

stomaco

intestino  
(con valvola  
spirale)

milza

ovidutto



uova  
(con guscio)

