

# World Journal of *Clinical Cases*

*World J Clin Cases* 2013 April 16; 1(1): 1-70



## Contents

Monthly Volume 1 Number 1 April 16, 2013

### EDITORIAL

- 1 What is the purpose of launching the World Journal of Clinical Cases?  
*Yoshida S*
- 4 Current concepts on spinal arthrodesis in degenerative disorders of the lumbar spine  
*Lykissas MG, Aichmair A*

### MINIREVIEW

- 13 Proteinuria in paediatric patients with human immunodeficiency virus infection  
*Giacomet V, Erba P, Di Nello F, Coletto S, Viganò A, Zuccotti G*

### CLINICAL PRACTICE

- 19 Endoscopic papillary balloon dilation for difficult common bile duct stones: Our experience  
*Zippi M, De Felici I, Pica R, Traversa G, Occhigrossi G*

### CASE REPORT

- 25 Gastric hyperplastic polyps causing upper gastrointestinal hemorrhage in a young adult  
*Secemsky BJ, Robinson KR, Krishnan K, Matkowskyj KA, Jung BH*
- 28 Saphenous graft on transesophageal echocardiogram masquerading as an abnormal vascular communication into the right atrium  
*Cao L, Farooqui MA, Wood W, Cahill J, Movahed A*
- 31 Low ADAMTS-13 in plavix induced thrombotic thrombocytopenic purpura  
*Cao LB, Jones C, Movahed A*
- 34 Intracystic hemorrhage in a non-endometriotic mullerian vaginal cyst  
*Rivlin ME, Meeks GR, Ghafar MA, Lewin JR*
- 37 Hodgkin's lymphoma coexisting with liver failure secondary to acute on chronic hepatitis B  
*Palta R, McClune A, Esrason K*
- 41 Fulminant sepsis after liver biopsy: A long forgotten complication?  
*Claudi C, Henschel M, Vogel J, Schepke M, Biecker E*

- 44 Treatment of a patient with congenital analbuminemia with atorvastatin and albumin infusion  
*Del Ben M, Angelico F, Loffredo L, Violi F*
- 49 Schwannoma of the rectum: A case report and literature review  
*Zippi M, Pica R, Scialpi R, Cassieri C, Avallone EV, Occhigrossi G*
- 52 Liver failure in an obese middle-aged woman after biliointestinal bypass  
*Sgambato D, Cotticelli G, de Sio I, Funaro A, Del Prete A, de Sio C, Romano L, Federico A, Gravina A, Miranda A, Loguercio C, Romano M*
- 56 Can neck swelling lead to spinal cord compression?  
*Costi E, Roca E, Spanu F, Nicolosi F, Nodari G, Fontanella M, Panciani PP*
- 59 Tumour induced osteomalacia due to a sinonasal hemangiopericytoma: A case report  
*Jamal SA, Dickson BC, Radziunas I*
- 64 Low grade chondrosarcoma of the nasal septum  
*Lee DH, Jung SH, Yoon TM, Lee JK, Joo YE, Lim SC*
- 67 Oral rehabilitation of a Parkinson's patient: A case report  
*Singh Y, Saini M, Garg N*

**APPENDIX** I-V Instructions to authors

**ABOUT COVER** Editor-in-Chief of *World Journal of Clinical Cases*, Shuhei Yoshida, MD, PhD, Division of Gastroenterology, Harvard Medical School, Beth Israel Deaconess Medical Center, 330 Brookline Avenue, Boston, MA 02115, United States

**AIM AND SCOPE** *World Journal of Clinical Cases* (*World J Clin Cases*, *WJCC*, online ISSN xxxx-xxxx, DOI: 10.xxxx) is a peer-reviewed open access academic journal that aims to guide clinical practice and improve diagnostic and therapeutic skills of clinicians.

The primary task of *WJCC* is to rapidly publish high-quality Autobiography, Case Report, Clinical Case Conference (Clinicopathological Conference), Clinical Management, Diagnostic Advances, Editorial, Field of Vision, Frontier, Medical Ethics, Original Articles, Clinical Practice, Meta-Analysis, Minireviews, Review, Therapeutics Advances, and Topic Highlight, in the fields of allergy, anesthesiology, cardiac medicine, clinical genetics, clinical neurology, critical care, dentistry, dermatology, emergency medicine, endocrinology, family medicine, gastroenterology and hepatology, geriatrics and gerontology, hematology, immunology, infectious diseases, internal medicine, obstetrics and gynecology, oncology, ophthalmology, orthopedics, otolaryngology, pathology, pediatrics, peripheral vascular disease, psychiatry, radiology, rehabilitation, respiratory medicine, rheumatology, surgery, toxicology, transplantation, and urology and nephrology.

**INDEXING/ABSTRACTING** *World Journal of Clinical Cases* is now indexed in Digital Object Identifier.

**FLYLEAF** I-V Editorial Board

**EDITORS FOR THIS ISSUE** Responsible Assistant Editor: *Shuai Ma* Responsible Science Editor: *Xiu-Xia Song*  
 Responsible Electronic Editor: *Xiao-Mei Zheng*  
 Proofing Editor-in-Chief: *Lian-Sheng Ma*

**NAME OF JOURNAL**  
*World Journal of Clinical Cases*

**ISSN**  
 ISSN xxxx-xxxx (online)

**LAUNCH DATE**  
 April 16, 2013

**FREQUENCY**  
 Monthly

**EDITOR-IN-CHIEF**  
**Giuseppe Di Lorenzo, MD, PhD, Professor**, Genitourinary Cancer Section and Rare-Cancer Center, University Federico II of Napoli, Via Sergio Pansini, 5 Ed. 1, 80131, Naples, Italy

**Jan Jacques Michiels, MD, PhD, Professor**, Primary Care, Medical Diagnostic Center Rijnmond Rotterdam, Bloodcoagulation, Internal and Vascular Medicine, Erasmus University Medical Center, Rotterdam, Goodheart Institute and Foundation, Erasmus Tower, Veemnos 13, 3069 AT, Erasmus City, Rotterdam, The Netherlands

**Sandro Vento, MD**, Department of Internal Medicine,

University of Botswana, Private Bag 00713, Gaborone, Botswana

**Shuhei Yoshida, MD, PhD**, Division of Gastroenterology, Beth Israel Deaconess Medical Center, Dana 509, Harvard Medical School, 330 Brookline Ave, Boston, MA 02215, United States

**EDITORIAL OFFICE**  
 Jin-Lei Wang, Director  
 Xiu-Xia Song, Vice Director  
*World Journal of Clinical Cases*  
 Room 903, Building D, Ocean International Center, No. 62 Dongsihuan Zhonglu, Chaoyang District, Beijing 100025, China  
 Telephone: +86-10-85381891  
 Fax: +86-10-85381893  
 E-mail: [wjcc@wjgnet.com](mailto:wjcc@wjgnet.com)  
<http://www.wjgnet.com>

**PUBLISHER**  
 Baishideng Publishing Group Co., Limited  
 Flat C, 23/F, Lucky Plaza,  
 315-321 Lockhart Road, Wan Chai,  
 Hong Kong, China  
 Fax: +852-6555-7188  
 Telephone: +852-3177-9906

E-mail: [bpgoffice@wjgnet.com](mailto:bpgoffice@wjgnet.com)  
<http://www.wjgnet.com>

**PUBLICATION DATE**  
 April 16, 2013

**COPYRIGHT**  
 © 2013 Baishideng. Articles published by this Open Access journal are distributed under the terms of the Creative Commons Attribution Non-commercial License, which permits use, distribution, and reproduction in any medium, provided the original work is properly cited, the use is non commercial and is otherwise in compliance with the license.

**SPECIAL STATEMENT**  
 All articles published in this journal represent the viewpoints of the authors except where indicated otherwise.

**INSTRUCTIONS TO AUTHORS**  
 Full instructions are available online at [http://www.wjgnet.com/wjcc/g\\_info\\_20100722180909.htm](http://www.wjgnet.com/wjcc/g_info_20100722180909.htm)

**ONLINE SUBMISSION**  
<http://www.wjgnet.com/esp/>

## Treatment of a patient with congenital analbuminemia with atorvastatin and albumin infusion

Maria Del Ben, Francesco Angelico, Lorenzo Loffredo, Francesco Violi

Maria Del Ben, Francesco Angelico, Lorenzo Loffredo, Francesco Violi, Clinica Medica I, Sapienza University, 00161 Rome, Italy

Author contributions: All authors contributed to the writing of the manuscript and approved the final manuscript.

Correspondence to: Francesco Angelico, Professor, Clinica Medica I, Sapienza University, Viale del Policlinico 155, 00161 Rome, Italy. [francesco.angelico@uniroma1.it](mailto:francesco.angelico@uniroma1.it)

Telephone: +39-6-49972249 Fax: +39-6-49972249

Received: November 25, 2012 Revised: January 24, 2013

Accepted: February 5, 2013

Published online: April 16, 2013

### Abstract

Congenital analbuminemia is a rare autosomic recessive inherited disorder characterized by low plasma albumin and hypercholesterolemia, which may increase cardiovascular risk. Patients are essentially asymptomatic, apart from ease of fatigue, minimal ankle oedema and hypotension. There is no accepted strategy for safely treating both hypercholesterolemia and analbuminemia in order to eventually decrease the atherosclerotic risk. We report a case of congenital analbuminemia (1.0 g/dL) in a 38-year-old male with hypercholesterolemia (range: 406-475 mg/dL) and severe arterial dysfunction [no brachial artery flow-mediated dilation (FMD)]. Long-term, cholesterol-lowering treatment with atorvastatin was associated with the appearance of peripheral edema. Two-months of infusion with albumin improved FMD (7%) and reduced serum cholesterol (273 mg/dL), supporting the hypothesis of a compensatory role of hypercholesterolemia. Statin treatment, together with periodical albumin infusions, may contribute to the safe reduction of cardiovascular risk.

© 2013 Baishideng. All rights reserved.

**Key words:** Analbuminemia; Hypercholesterolemia; Atorvastatin; Albumin infusion; Endothelial dysfunction

**Core tip:** Congenital analbuminemia is characterized by low plasma albumin and compensatory hypercholesterolemia, which may increase cardiovascular risk. We report a case of congenital analbuminemia (1.0 g/dL) in a 38-year-old male with hypercholesterolemia (range: 406-475 mg/dL) and severe arterial dysfunction [no brachial artery flow-mediated dilation (FMD)]. Long-term, cholesterol-lowering treatment with atorvastatin was associated with the appearance of peripheral edema. Two-months of infusion with albumin improved FMD (7%) and reduced serum cholesterol (273 mg/dL). Statin treatment, together with periodical albumin infusions, may contribute to the safe reduction of cardiovascular risk.

Del Ben M, Angelico F, Loffredo L, Violi F. Treatment of a patient with congenital analbuminemia with atorvastatin and albumin infusion. *World J Clin Cases* 2013; 1(1): 44-48 Available from: URL: <http://www.wjgnet.com/wjcc/full/v1/i1/44.htm> DOI: <http://dx.doi.org/10.1000/wjcc.v1.i1.44>

### INTRODUCTION

Congenital analbuminemia is a rare autosomic recessive inherited disorder in which the subject has no or little plasma albumin<sup>[1-3]</sup>. Analbuminemia is attributable to defects in the gene coding for albumin which is located on chromosome 4 and is split into 15 exons by 14 intervening introns<sup>[4,5]</sup>. Multiple mutations causing analbuminemia have been identified in the homozygous state<sup>[6-8]</sup>. The estimated prevalence is less than one in a million and to date, fewer than 50 cases have been reported worldwide. Although it is extremely rare, analbuminemia may teach us important pathophysiological lessons.

Albumin is the major plasma protein and the most important for maintaining plasma colloid oncotic pressure and preventing systemic edema<sup>[9]</sup>. It is also an important circulating antioxidant and a transporter of many

less soluble metabolites<sup>[9]</sup>. Surprisingly, the absence of albumin is tolerable and most patients are detected fortuitously. In fact, patients are essentially asymptomatic, apart from ease of fatigue, minimal ankle oedema and hypotension<sup>[10-13]</sup>.

In these patients the body is able to compensate for the lack of albumin through the synthesis of immunoglobulins and other serum proteins such as ceruloplasmin, fibrinogen and transferrin, but particularly through an increased secretion of apolipoprotein-B from the liver<sup>[14,15]</sup>. Patients have enhanced plasma low density lipoprotein-cholesterol (LDL-C) levels, normal or reduced high density lipoprotein-cholesterol (HDL-C) and normal triglycerides, possibly leading to premature atherosclerosis and cardiovascular events<sup>[16-18]</sup>. Indeed, hypoalbuminemia is strongly associated to cardiovascular disease in patients with nephrotic syndrome and in hemodialysis patients, where an inverse association between albumin and both total and LDL-C is observed<sup>[19]</sup>. Based on this, congenital analbuminemia should be associated with premature atherosclerosis<sup>[20]</sup> and thrombotic events although, no data on atherosclerotic risk have been reported so far.

Consequently, there is no accepted strategy for safely treating both hypercholesterolemia and analbuminemia in order to eventually decrease the atherosclerotic risk.

## CASE REPORT

### Previous medical history

A 38-year-old Italian man was admitted with severe hypercholesterolemia and congenital analbuminemia. Born in 1973 from healthy and non-sanguineous parents, he received replacement therapy with human serum albumin for the presence of mild oedema in his lower limbs and eyelids<sup>[21]</sup>. At 1 mo old he was admitted to the children's hospital where laboratory examinations revealed a reduced serum total protein of 3.2 g/dL and almost undetectable albumin but with normal urinary protein excretion and a remarkable increase in serum cholesterol (222 mg/dL). During hospitalization, he received replacement therapy with human albumin and was discharged at 6 mo of age, free of oedemas and in good general condition. He was followed for 8 years with periodic laboratory check ups, which showed an absence of the albumin peak in protein electrophoresis, thus confirming the initial diagnosis of congenital analbuminemia associated with severe hypercholesterolemia (total cholesterol > 400 mg/dL). Evaluation of the child's family revealed no members with hypoalbuminemia or familial hypercholesterolemia.

### Clinical presentation

After 21 years of life without any major clinical complication, the patient was referred to our outpatient clinic for the treatment of hypercholesterolemia. His past clinical history was unremarkable except for some lipotymic events and the presence of mild ankle oedema during the

hot season after standing for a long time. He had taken no medications regularly. The physical examination was within normal limits with no signs of oedema of the lower limbs, and no pleuric or ascitic effusion. His arterial blood pressure was 110/70 mmHg, with a body weight of 80 kg and a body mass index of 24.7 kg/m<sup>2</sup>. Resting and exercise electrocardiogram, arterial blood pressure monitoring, mono/bidimensional echocardiogram, echocolor doppler studies of the carotids and of peripheral arteries were without pathological findings and confirmed the absence of clinical signs of atherosclerotic complications. However, on several occasions the brachial artery flow-mediated dilation (FMD) test<sup>[22]</sup>, a surrogate marker of atherosclerotic disease, confirmed the existence of severe arterial dysfunction (absence of post-ischemic arterial dilatation). No tendon xanthomas were detected.

Repeated laboratory examination revealed serum total protein ranging from 5.0 to 5.2 g/dL and serum albumin from 1.0 to 1.2 g/dL. Cellulose-acetate electrophoresis revealed the absence of an albumin peak. Renal function tests, urinalysis and urinary protein excretion were normal. The patient showed a remarkable elevation in serum total-cholesterol (range, 406-475 mg/dL), LDL-C (range, 317-379 mg/dL) and apolipoprotein-B (> 200 mg/dL) with normal HDL-cholesterol and triglyceride levels. Serum lipoprotein(a), assessed by monoclonal-based enzyme-linked immuno-absorbent assay, had the remarkably high value of 90.5 mg/dL (normal < 30 mg/dL). No corneal arcus or other signs of dyslipidemia were present.

Our patient is the first case of congenital analbuminemia attributable to compound heterozygosity for 2 new mutations in the exons 10 and 11 of albumin gene<sup>[5]</sup>.

### Response to atorvastatin treatment

The patient received a American Heart Association step-1 low-cholesterol, low-saturated-fat diet on his first visit, without any significant decrease in serum lipids over a 5-mo period (total cholesterol from 409 to 397 mg/dL; LDL-C from 336 to 328 mg/dL, apolipoprotein-B from 225 to 203 mg/dL). Treatment with atorvastatin was then started at the initial daily dose of 10 mg, increased to 20 mg at week 5 and to 40 mg at week 21<sup>[23]</sup>. Baseline and on-treatment lipid and lipoprotein data are reported in Table 1. After 6 mo of drug treatment, total and LDL-C dropped by 37.7% and by 50.6% respectively and HDL-C increased by 13.4%. Moreover, apolipoprotein-B and lipoprotein(a) were decreased by 18.7% and 19.7% respectively while apolipoprotein-A1 was increased by 65.0%. The treatment was safe and well tolerated with no increases in creatine-kinases or in liver enzymes. Total and LDL-C, apolipoprotein-B and lipoprotein(a) reached pre-treatment values only 2 wk after stopping atorvastatin. Based on the above favourable results, long-term treatment with atorvastatin 40 mg was prescribed.

### Response to albumin infusions

After 2 years on 40 mg/d atorvastatin treatment, the pa-

**Table 1** Changes in serum lipid profile during treatment with atorvastatin at increasing dosages

Time	Treatment	TC (mg/dL)	TG (mg/dL)	HDL-C (mg/dL)	LDL-C (mg/dL)	Apo A1 (mg/dL)	Apo B (mg/dL)	Lp (a) (mg/dL)	ALT (UI)	AST (UI)	CK (U/L)	Alb (g/L)
Week 20	Diet	409	97	53	336		225		20	26	195	1.1
Week 0	Diet	397	85	52	328	124	203	90.5	18	18	162	0.8
Week 1	At 10 mg	384	144	45	310				25	30	193	0.8
Week 2	At 10 mg	307	104	52	234				18	20	181	0.8
Week 3	At 10 mg	284	122	45	214				21	22	138	0.7
Week 4	At 10 mg	261	111	44	194	162	151	85.3	21	15	147	0.7
Week 5	At 20 mg	303	100	60	223				14	20	160	0.8
Week 6	At 20 mg	290	99	61	209				20	20	147	0.7
Week 8	At 20 mg	240	130	49	165			80.0	19	21	123	0.8
Week 10	At 20 mg	263	93	45	199				22	15	123	0.8
Week 12	At 20 mg	264	84	36	211				25	20	192	0.7
Week 14	At 20 mg	264	88	47	199				23	17	172	0.8
Week 16	At 20 mg	250	83	49	184			76.6	22	17	142	0.7
Week 18	At 20 mg	279	119	42	213				17	17	131	0.7
Week 20	At 20 mg	272	90	57	197	224	160		23	24	195	1.0
Week 21	At 40 mg	243	90	59	166	199	165	72.6	25	30	189	0.7
Week 26	Diet	375	113	52	300			89.6	19	15	153	
Week 28	Diet	435	124	51	359	224	206		22	10	137	0.6

TC: Total cholesterol; TG: Triglycerides; HDL-C: High density lipoprotein-cholesterol; LDL: Low density lipoprotein-cholesterol; Apo: Apolipoprotein; AST: Aspartate aminotransferase; ALT: Alanine aminotransferase; CK: Creatine phosphokinase; Alb: Albumin.



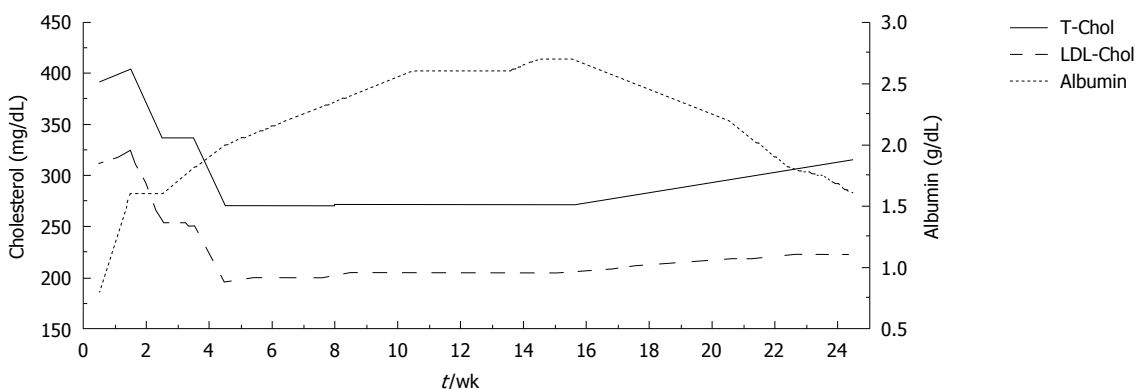

**Figure 1** Variation of plasma albumin (g/dL) and of total and low density lipoprotein cholesterol (mg/dL) during albumin infusions and after albumin discontinuation. LDL: Low density lipoprotein; TC: Total cholesterol.

tient complained of severe bilateral, gravity-dependent, oedema and painless swelling of the ankles and lower legs.

At that time serum cholesterol and albumin were 360 mg/dL and 0.8 g/dL, respectively. Therefore, statin therapy was stopped and oral furosemide (25 mg/d) treatment was prescribed.

In addition, starting 1 mo later, human albumin (20 g) was infused over a period of 8 wk (two infusions during the first week and one per week thereafter). During the treatment course, blood samples were taken immediately before each albumin infusion in order to evaluate long-term changes in serum lipids and albumin. Serum albumin levels rose remarkably from 0.8 to 2.7 g/dL, while a progressive decrease in total and serum cholesterol was observed (total cholesterol from 391 to 273 mg/dL; LDL-C from 312 to 196 mg/dL) (Figure 1). No alterations in liver and kidney function were observed after the peripheral infusion of albumin.

Albumin infusion was also associated with recovery from symptoms of peripheral oedema and an increase in FMD (from 0% to 7%).

During the 4 mo after albumin discontinuation, a mild, progressive increase of total and LDL-C was observed (total cholesterol up to 333 mg/dL; LDL-C up to 249 mg/dL) which was paralleled by a progressive decrease of serum albumin (from 2.7 to 1.4 g/dL).

## DISCUSSION

So far, more than 50 analbuminemia-causing homozygote or compound heterozygote mutations of the albumin gene have been reported<sup>24</sup>. The majority of patients do not have major clinical complications and can live fairly normal lives. In fact, the lack of albumin is compensated by a severe hypercholesterolemia which is mainly caused by an increased rate of production of apo-B-containing lipoproteins in the liver and to a lesser extent by a decrease

in LDL catabolism<sup>[17,18]</sup>. Hypercholesterolemia, whether primary or secondary, is recognized as the most important risk factor for premature atherosclerosis and there is overwhelming evidence that lowering cholesterol decreases cardiovascular risk. Indeed, in our patient, the presence of severe arterial dysfunction, as assessed by the absence of post ischemic brachial artery dilation, was demonstrated on several occasions.

There are only two other cases in the literature of short-term treatment of hypercholesterolemia in human analbuminemics<sup>[18]</sup>. They relate to two South African adult patients who were treated with lipid-lowering diet and simvastatin at up to 40 mg day for a period of 20 wk. based on general experience with simvastatin, one patient responded as anticipated (LDL-C-48.3%), but the other responded less than expected (LDL-C-38.3%). However, both patients experienced a three- to fivefold increase in creatine-kinase.

In our patient a 21-wk period of drug treatment with atorvastatin, with the dose increasing in stages from 10 to 40 mg, resulted in a 50.6% reduction of serum LDL-C, eventually reaching a value close to the goal of 160 mg/dL. Short-term treatment was safe and well tolerated, and no clinical complaints or biochemical signs of hepatotoxicity, myopathy or dysproteidemia developed. However long-term lipoprotein cholesterol-lowering treatment led to a progressive decrease of oncotic pressure, due to the reduction of the compensatory hypercholesterolemia, with the consequent development of severe swelling of the ankles and lower legs.

Treatment with albumin infusions reversed peripheral edema and decreased serum cholesterol, supporting the hypothesis that severe hypercholesterolemia may represent a compensatory mechanism for the deficit of albumin.

We also observed an improvement in FMD after albumin infusion, suggesting a role for low albumin in eliciting artery dysfunction. As oxidative stress unfavourably influences FMD<sup>[25]</sup>, this favourable change may be interpreted as a combined antioxidant and cholesterol-lowering effect of albumin. Therefore, we suggest a direct correlation between albumin infusion and the improvement in FMD.

In conclusion, we describe a patient with analbuminemia in whom statin reduced serum cholesterol but was associated with the appearance of peripheral edema. Albumin infusions were also effective in reducing serum cholesterol and ameliorating artery dysfunction. Long-term atorvastatin therapy together with periodic albumin infusions may contribute to decreasing cardiovascular risk safely in this clinical setting.

## REFERENCES

- 1 **Buehler BA.** Hereditary disorders of albumin synthesis. *Ann Clin Lab Sci* 1978; **8**: 283-286 [PMID: 686645]
- 2 **Russi E, Weigand K.** Analbuminemia. *Klin Wochenschr* 1983; **61**: 541-545 [PMID: 6348399]

- 3 **Montgomery DA, Neill DW, Dowdle EB.** Idiopathic hypoalbuminaemia. *Clin Sci* 1962; **22**: 141-154 [PMID: 14475541]
- 4 **Minghetti PP, Ruffner DE, Kuang WJ, Dennison OE, Hawkins JW, Beattie WG, Dugaiczak A.** Molecular structure of the human albumin gene is revealed by nucleotide sequence within q11-22 of chromosome 4. *J Biol Chem* 1986; **261**: 6747-6757 [PMID: 3009475]
- 5 **Campagna F, Fioretti F, Burattin M, Romeo S, Sentinelli F, Bifulco M, Sirinian MI, Del Ben M, Angelico F, Arca M.** Congenital analbuminemia attributable to compound heterozygosity for novel mutations in the albumin gene. *Clin Chem* 2005; **51**: 1256-1258 [PMID: 15976105 DOI: 10.1373/clinchem.2005.048561]
- 6 **Minchiotti L, Galliano M, Kragh-Hansen U, Peters T.** Mutations and polymorphisms of the gene of the major human blood protein, serum albumin. *Hum Mutat* 2008; **29**: 1007-1016 [PMID: 18459107 DOI: 10.1002/humu.20754]
- 7 **Watkins S, Madison J, Galliano M, Minchiotti L, Putnam FW.** Analbuminemia: three cases resulting from different point mutations in the albumin gene. *Proc Natl Acad Sci USA* 1994; **91**: 9417-9421 [PMID: 7937781]
- 8 **Campagnoli M, Rossi A, Palmqvist L, Flisberg A, Niklasson A, Minchotti L, Galliano M.** A novel splicing mutation causes an undescribed type of analbuminemia. *Biochim Biophys Acta* 2002; **1586**: 43-49 [PMID: 11781148]
- 9 **Boldt J.** Use of albumin: an update. *Br J Anaesth* 2010; **104**: 276-284 [PMID: 20100698 DOI: 10.1093/BJA/aep393]
- 10 **Kallee E.** Bennhold's analbuminemia: a follow-up study of the first two cases (1953-1992). *J Lab Clin Med* 1996; **127**: 470-480 [PMID: 8621984]
- 11 **Reynaud JP, Sagniez M, Rousseau A, Nicolas G.** [Biological study of a case of analbuminemia]. *Sem Hop* 1983; **59**: 124-128 [PMID: 6301031]
- 12 **Dammacco F, Miglietta A, D'Addabbo A, Fratello A, Moschetta R, Bonomo L.** Analbuminemia: report of a case and review of the literature. *Vox Sang* 1980; **39**: 153-161 [PMID: 7010780]
- 13 **Berger GM, Stephen CR, Finestone A, Beatty DW.** Analbuminaemia. Clinical and laboratory features in a South African patient. *S Afr Med J* 1985; **67**: 418-422 [PMID: 3983720]
- 14 **Baldo-Enzi G, Baiocchi MR, Vigna G, Andrian C, Mosconi C, Fellin R.** Analbuminaemia: a natural model of metabolic compensatory systems. *J Inherit Metab Dis* 1987; **10**: 317-329 [PMID: 3126352]
- 15 **Rosipal S, Debreová M, Rosipal R.** A speculation about hypercholesterolemia in congenital analbuminemia. *Am J Med* 2006; **119**: 181-182 [PMID: 16443434]
- 16 **Baldo G, Fellin R, Manzato E, Baiocchi MR, Ongaro G, Baggio G, Fabiani F, Pauluzzi S, Crepaldi G.** Characterization of hyperlipidemia in two patients with analbuminemia. *Clin Chim Acta* 1983; **128**: 307-319 [PMID: 6851139]
- 17 **Maugeais C, Braschi S, Ouguerram K, Maugeais P, Mahot P, Jacotot B, Darmaun D, Magot T, Krempf M.** Lipoprotein kinetics in patients with analbuminemia. Evidence for the role of serum albumin in controlling lipoprotein metabolism. *Arterioscler Thromb Vasc Biol* 1997; **17**: 1369-1375 [PMID: 9261269 DOI: 10.1161/01.ATV.17.7.1369]
- 18 **Liang K, Vaziri ND.** HMG-CoA reductase, cholesterol 7alpha-hydroxylase, LCAT, ACAT, LDL receptor, and SRB-1 in hereditary analbuminemia. *Kidney Int* 2003; **64**: 192-198 [PMID: 12787409]
- 19 **Kaysen GA.** Albumin turnover in renal disease. *Miner Electrolyte Metab* 1998; **24**: 55-63 [PMID: 9397418]
- 20 **Demirsoy E, Sirin G, Ozker E.** Coronary artery bypass surgery in a patient with analbuminemia. *Tex Heart Inst J* 2011; **38**: 85-87 [PMID: 21423479]
- 21 **Papi N, Castiglioni A, Reale A.** Su di un caso di analbuminemia congenita. *Riv Ital Ped* 1983; **9**: 85-87
- 22 **Corretti MC, Anderson TJ, Benjamin EJ, Celermajer D, Char-**



Del Ben M *et al.* Treatment of congenital analbuminemia

- bonneau F, Creager MA, Deanfield J, Drexler H, Gerhard-Herman M, Herrington D, Vallance P, Vita J, Vogel R. Guidelines for the ultrasound assessment of endothelial-dependent flow-mediated vasodilation of the brachial artery: a report of the International Brachial Artery Reactivity Task Force. *J Am Coll Cardiol* 2002; **39**: 257-265 [PMID: 11788217 DOI: 10.1016/s0735-1097(01)01746-6]
- 23 **Del Ben M**, Burattin M, Arca M, Ceci F, Violi F, Angelico F. Treatment of severe hypercholesterolemia with atorvastatin in congenital analbuminemia. *Am J Med* 2004; **117**: 803-804 [PMID: 15541334]
- 24 Available from: URL: <http://www.albumin.org> (accessed 10/09/2012)
- 25 **Violi F**, Sanguigni V, Carnevale R, Plebani A, Rossi P, Finocchi A, Pignata C, De Mattia D, Martire B, Pietrogrande MC, Martino S, Gambineri E, Soresina AR, Pignatelli P, Martino F, Basili S, Loffredo L. Hereditary deficiency of gp91(phox) is associated with enhanced arterial dilatation: results of a multicenter study. *Circulation* 2009; **120**: 1616-1622 [PMID: 19805647 DOI: 10.1161/CIRCULATIONAHA.109.877191]

**P- Reviewer** Tan XR **S- Editor** Gou SX  
**L- Editor** Hughed D **E- Editor** Zheng XM





百世登

**Baishideng**®

Published by **Baishideng Publishing Group Co., Limited**

Flat C, 23/F., Lucky Plaza, 315-321 Lockhart Road,

Wan Chai, Hong Kong, China

Fax: +852-31158812

Telephone: +852-58042046

E-mail: [bpgoffice@wjgnet.com](mailto:bpgoffice@wjgnet.com)

<http://www.wjgnet.com>

