A

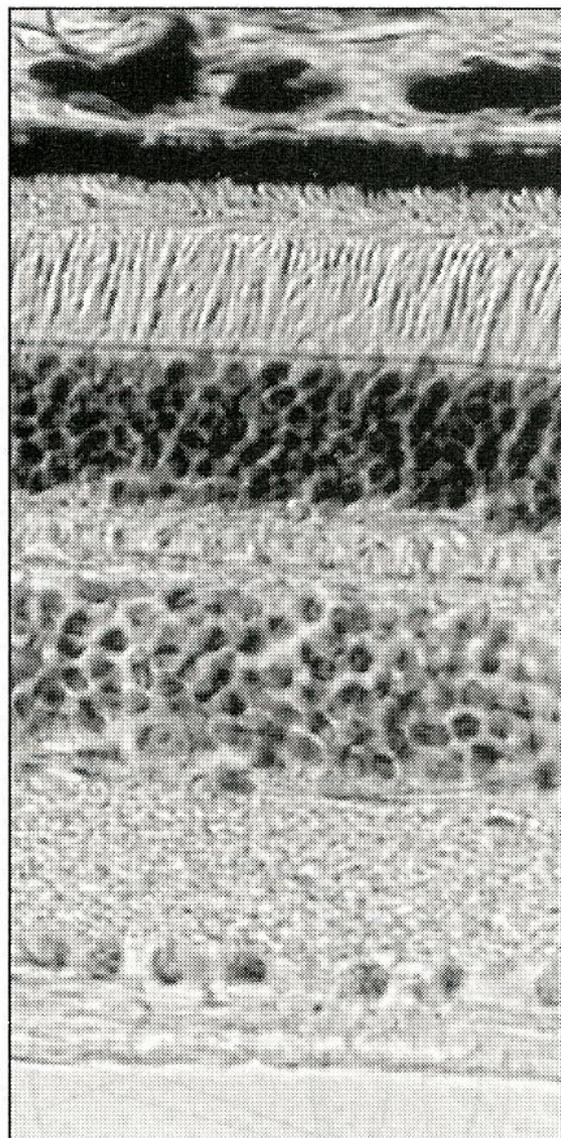

Luce

B

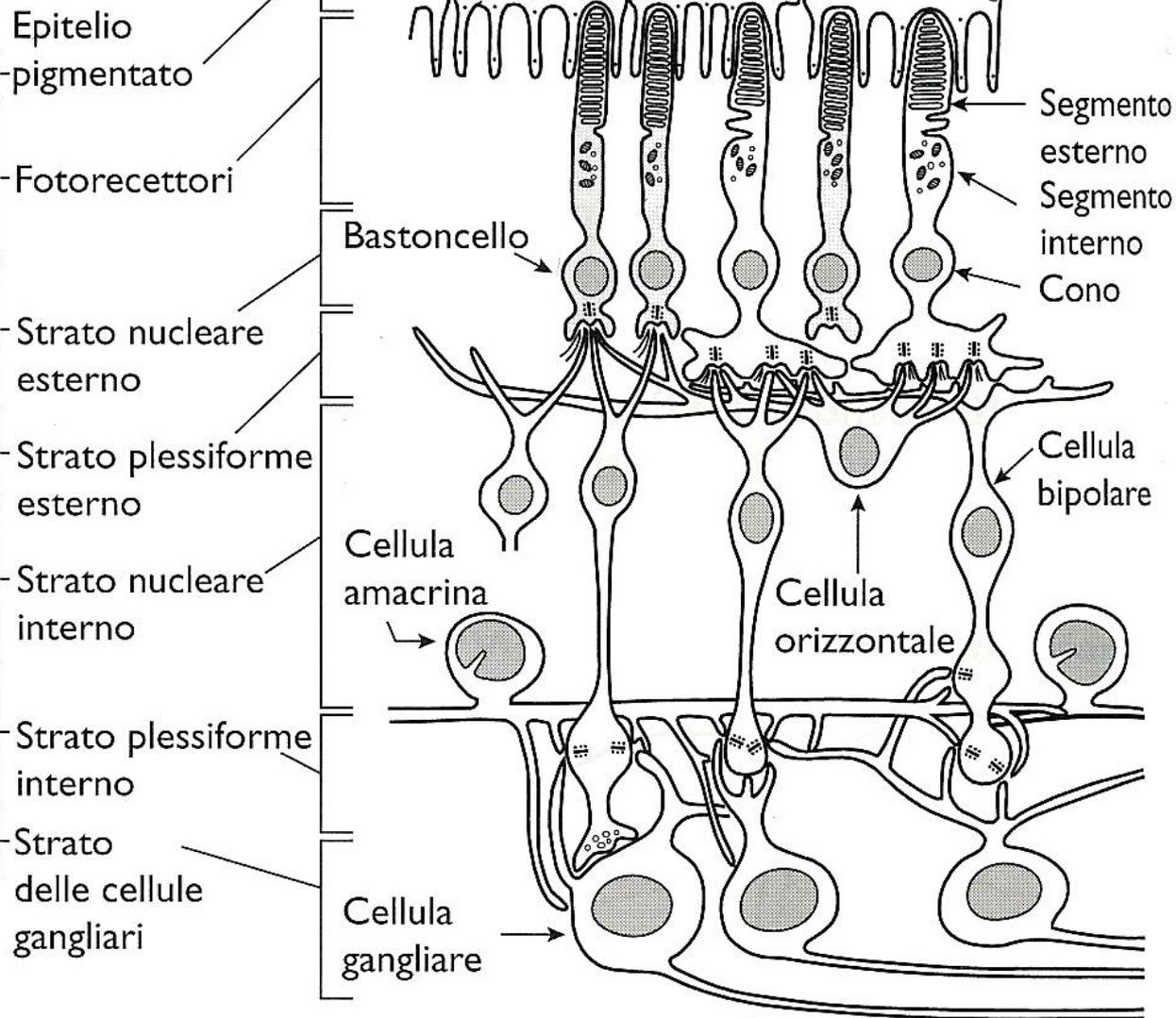

Luce







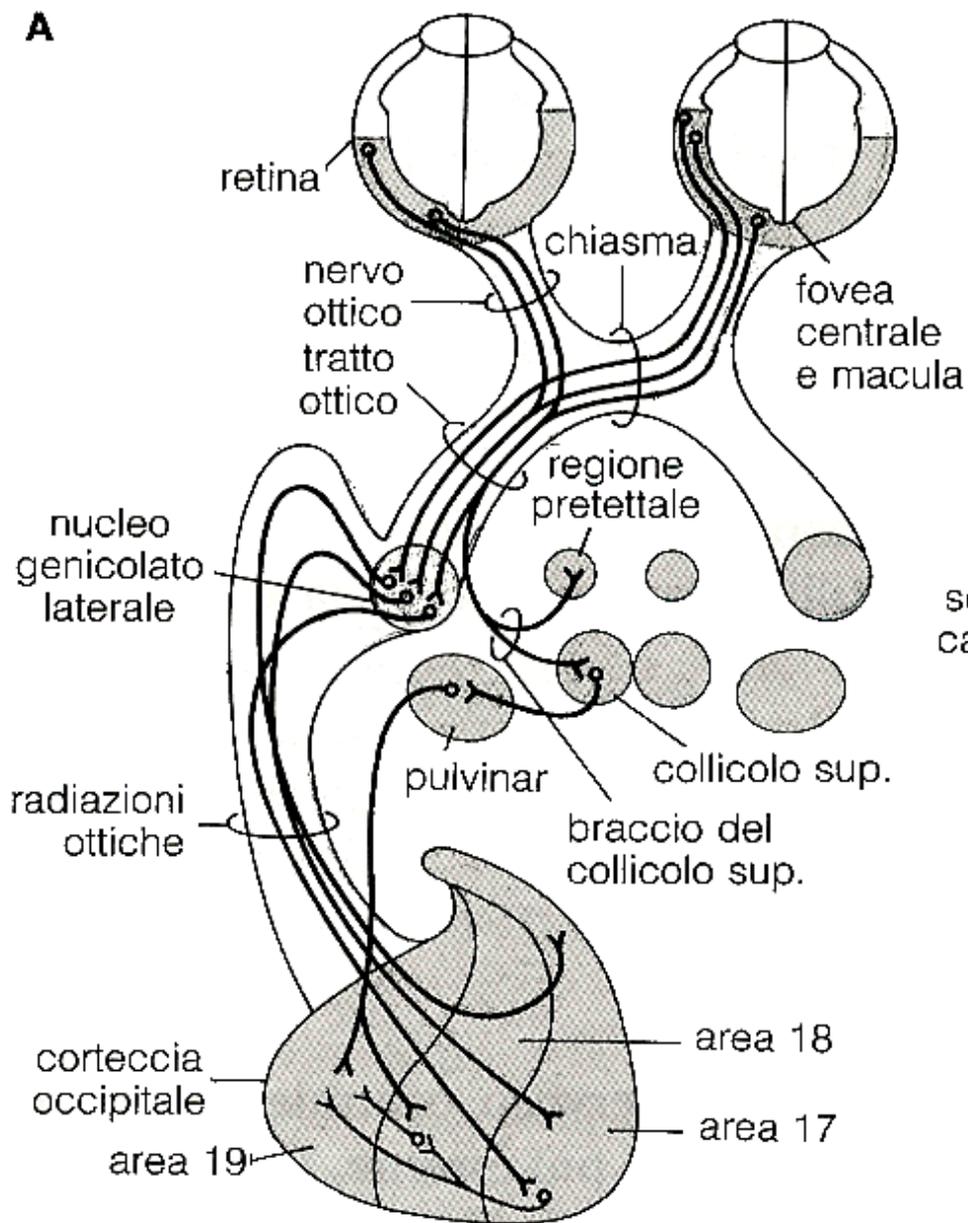

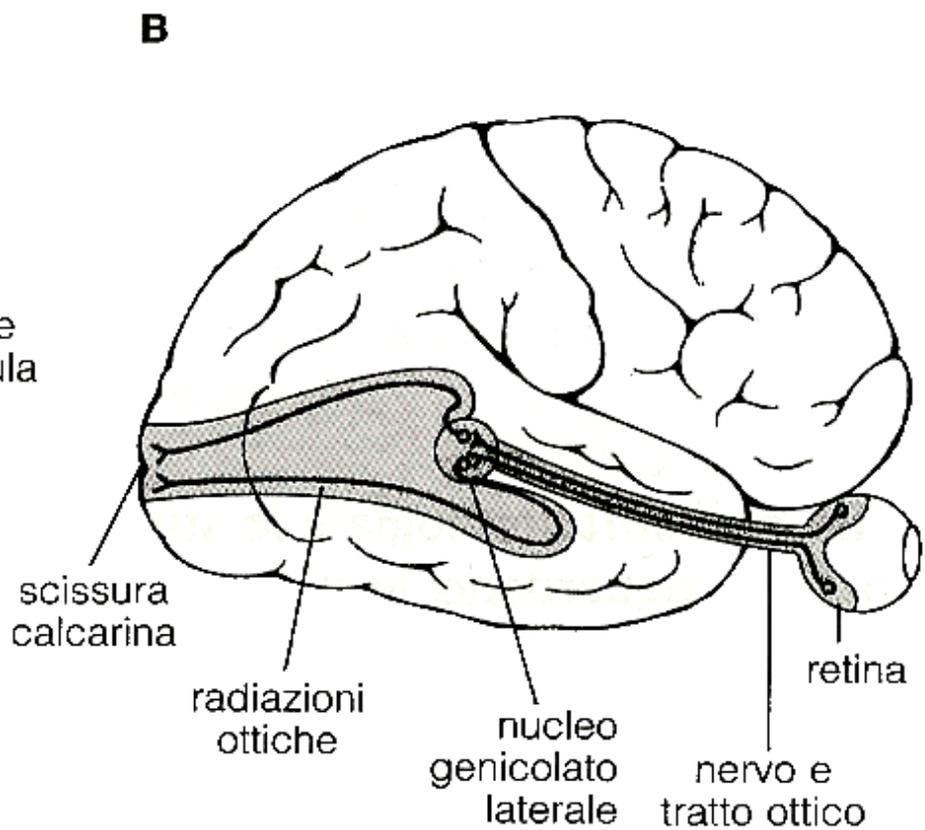

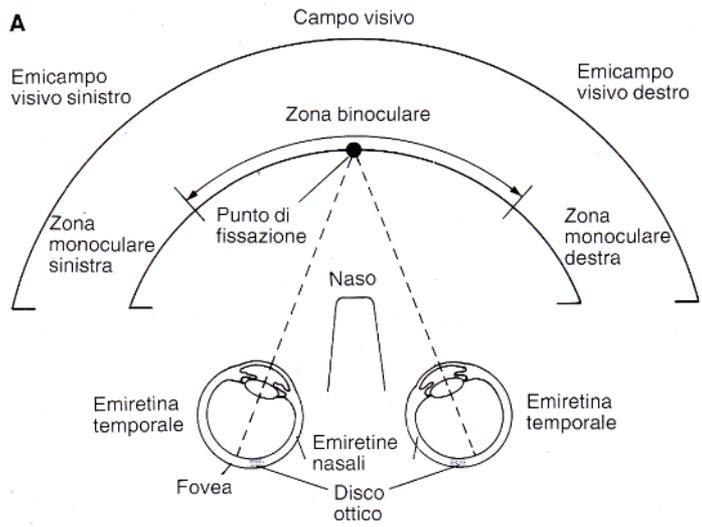

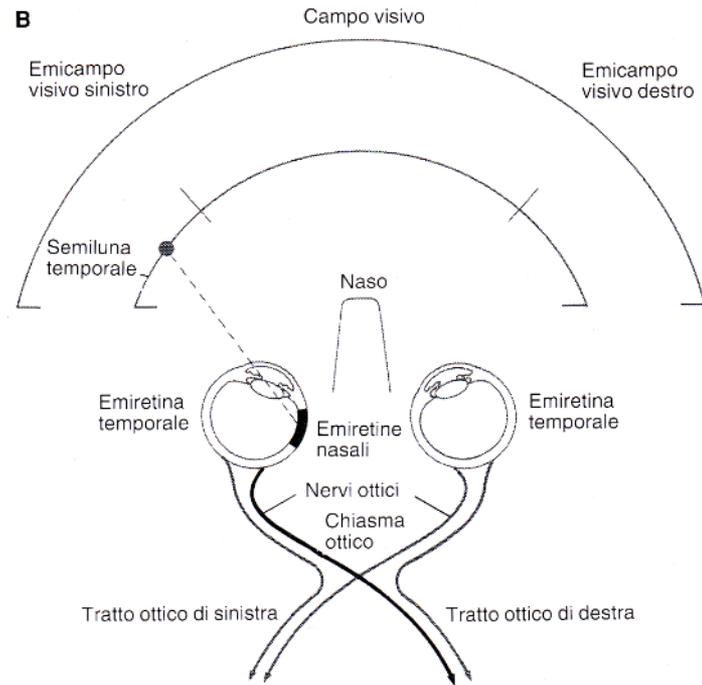

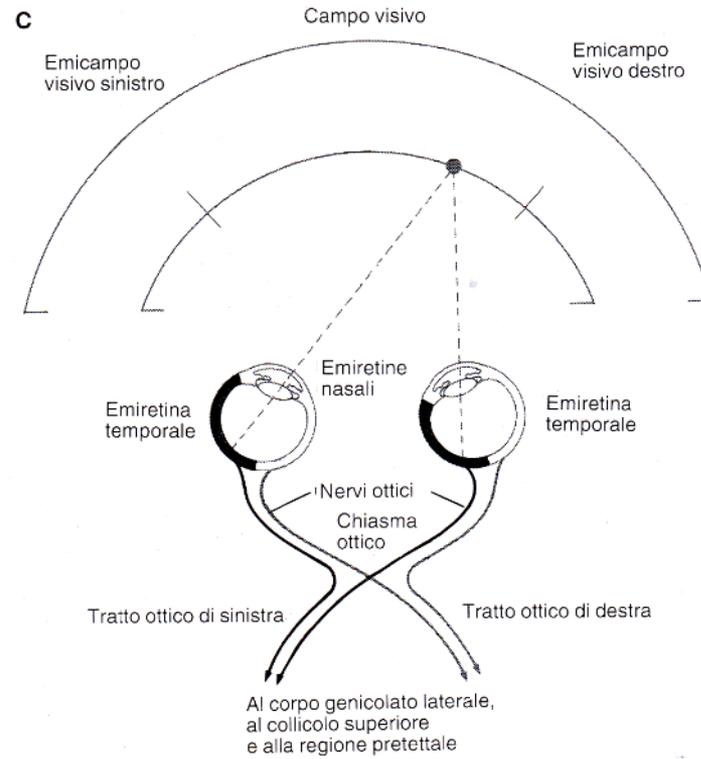

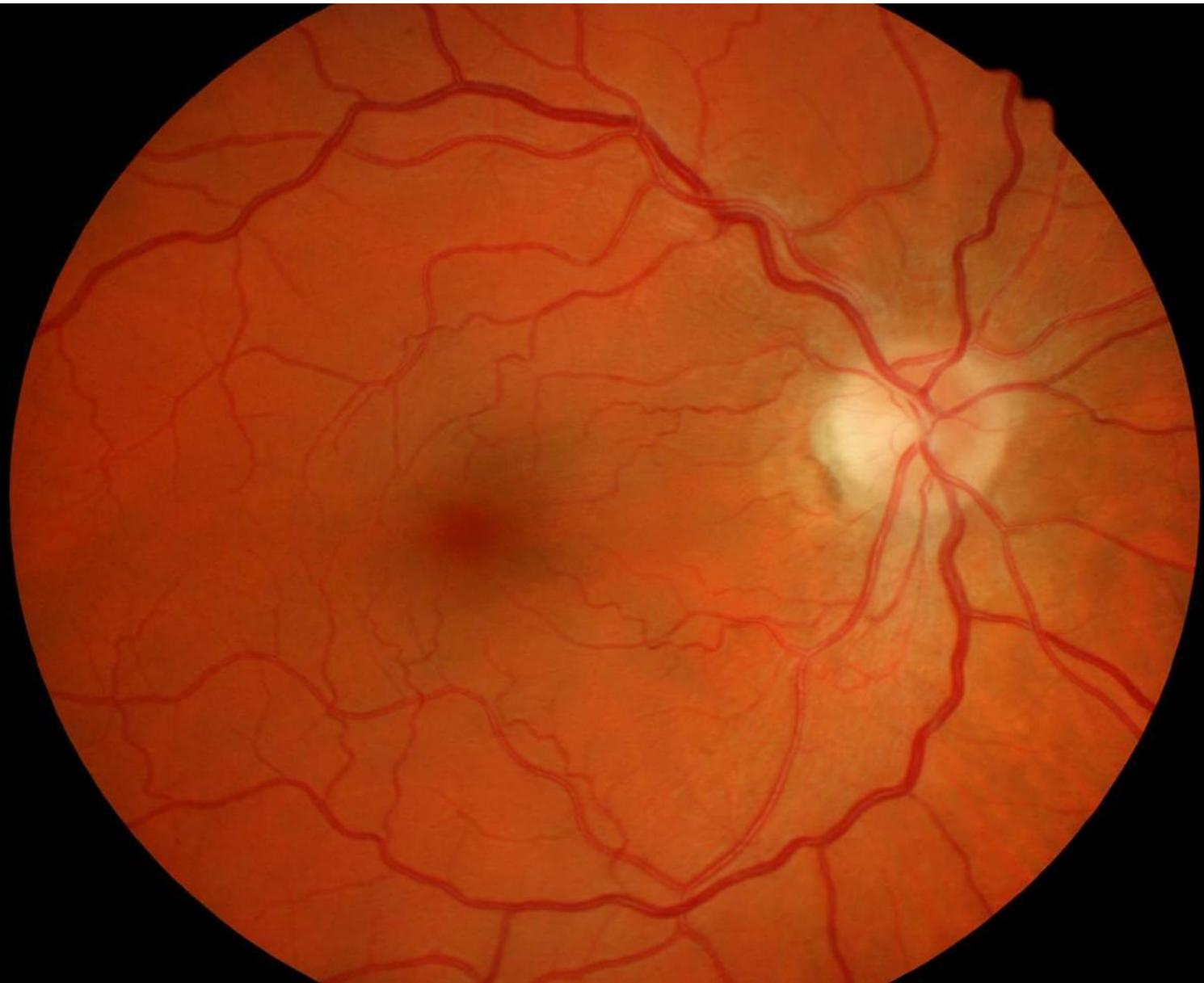

Normal retina



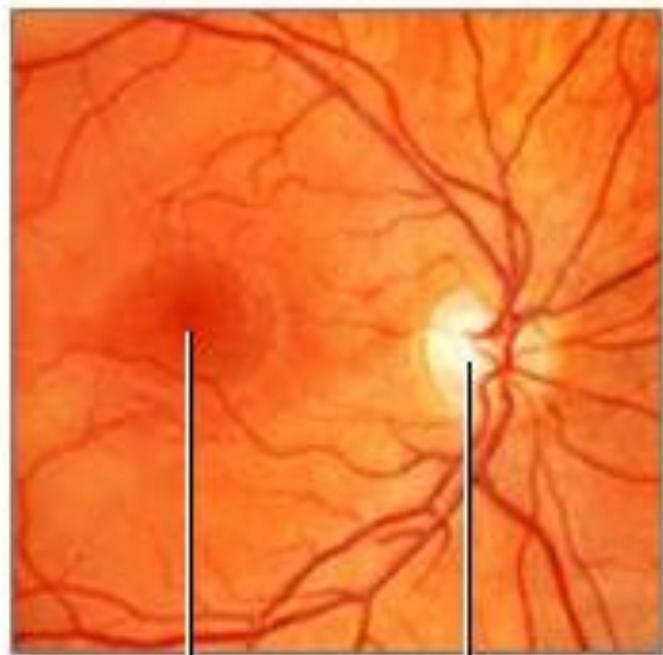

Macula

Optic disk

Retinopathy

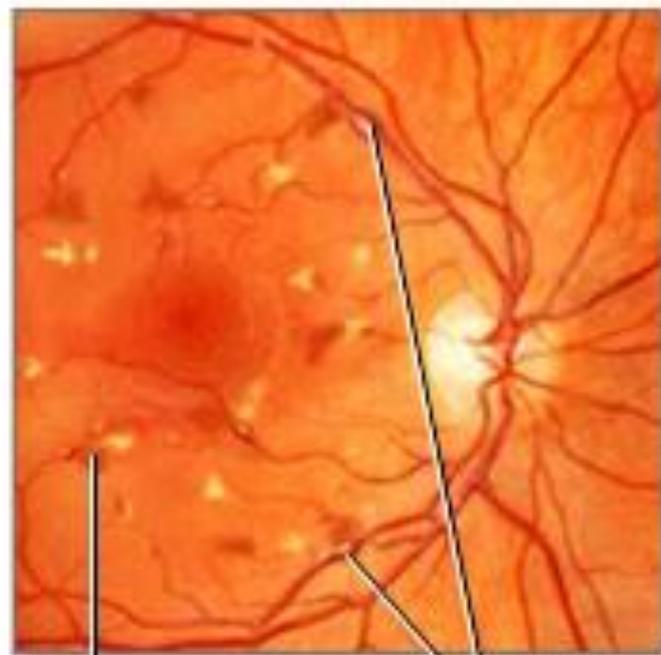

Hemorrhage

Aneurysms



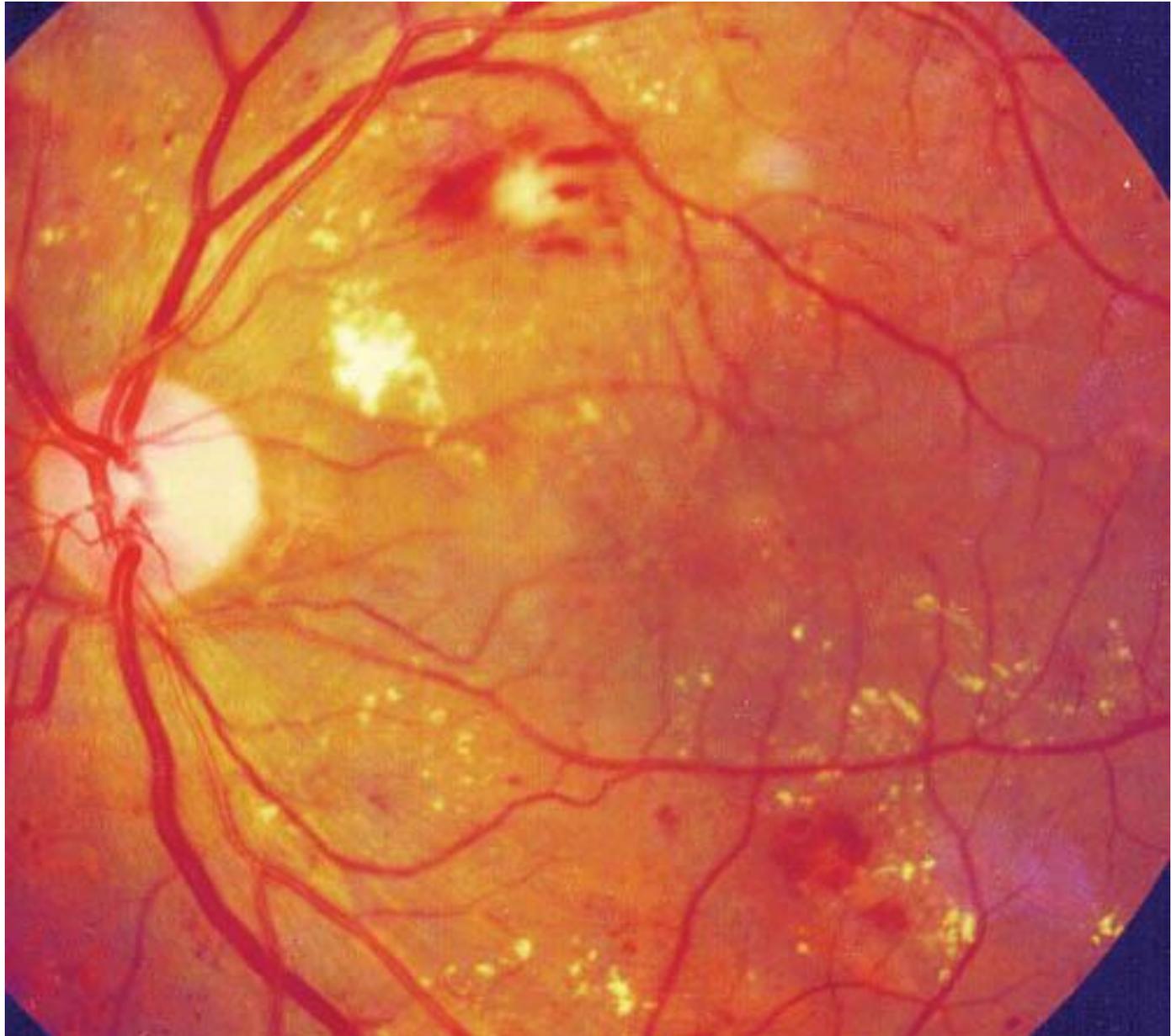

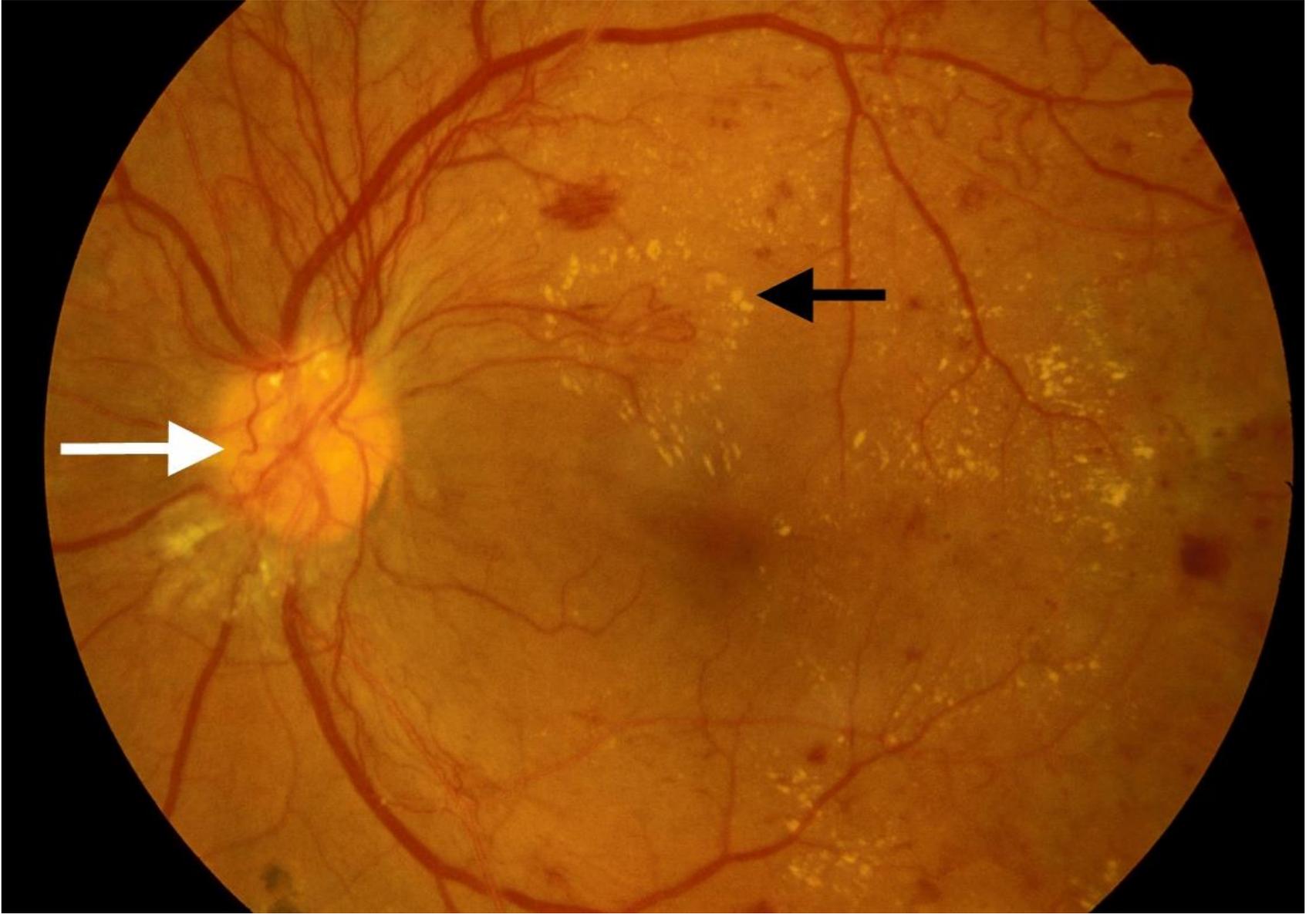

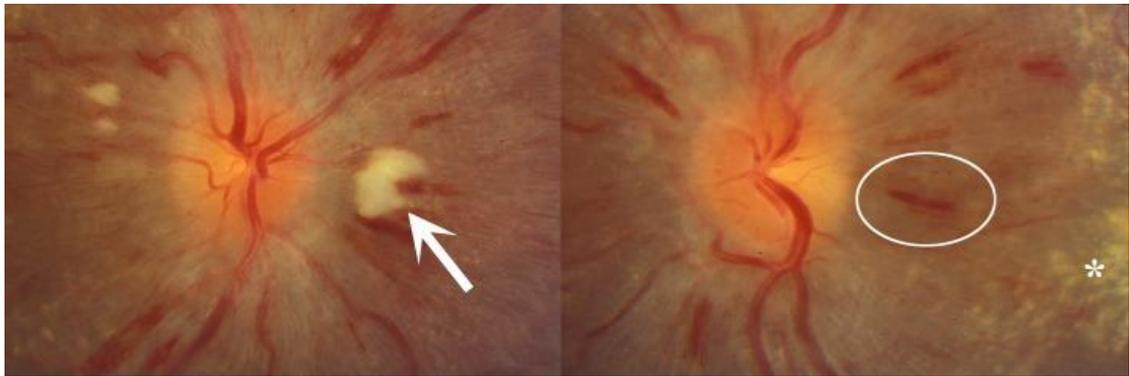

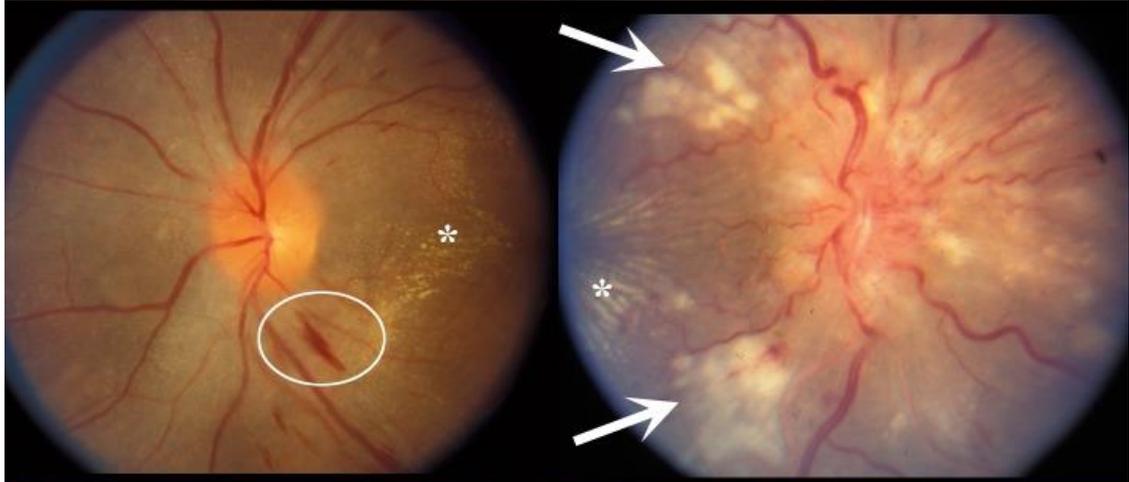

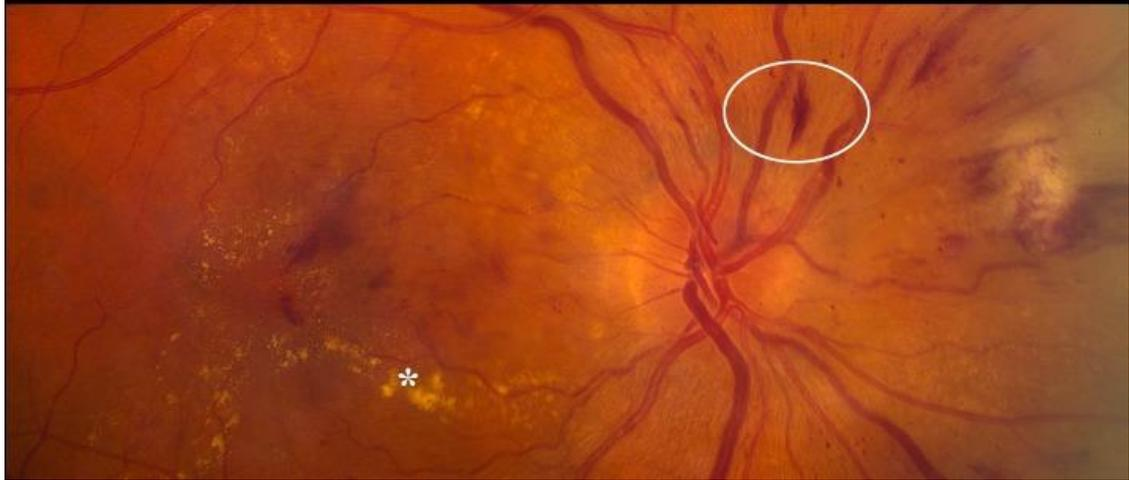

Papilla ottica normale

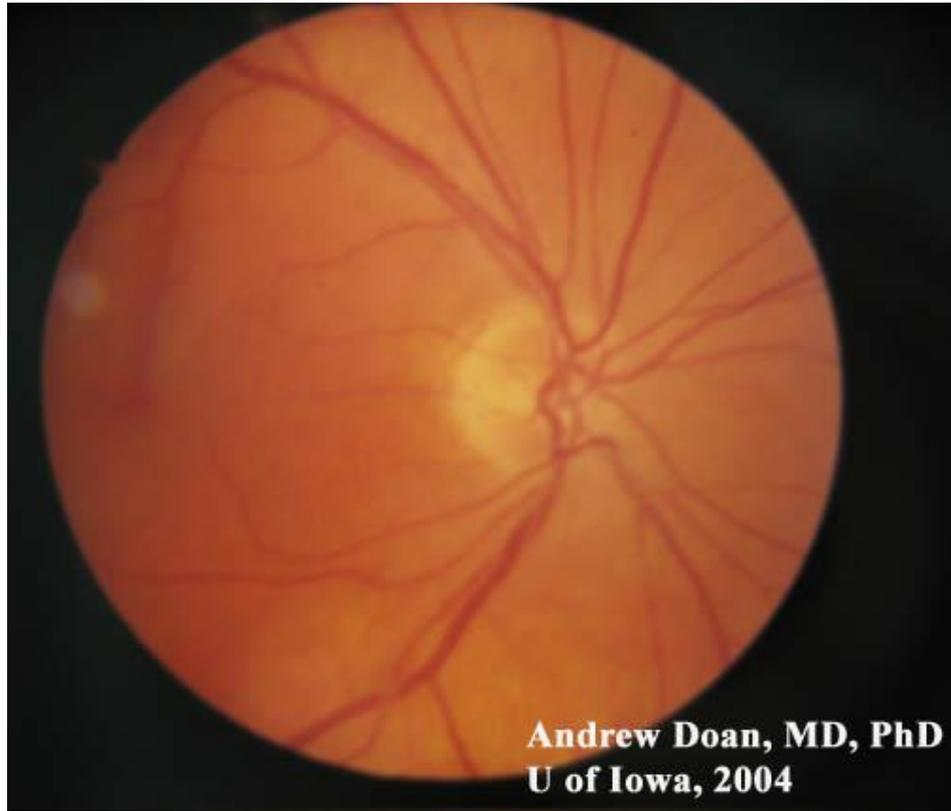

Papilla da stasi

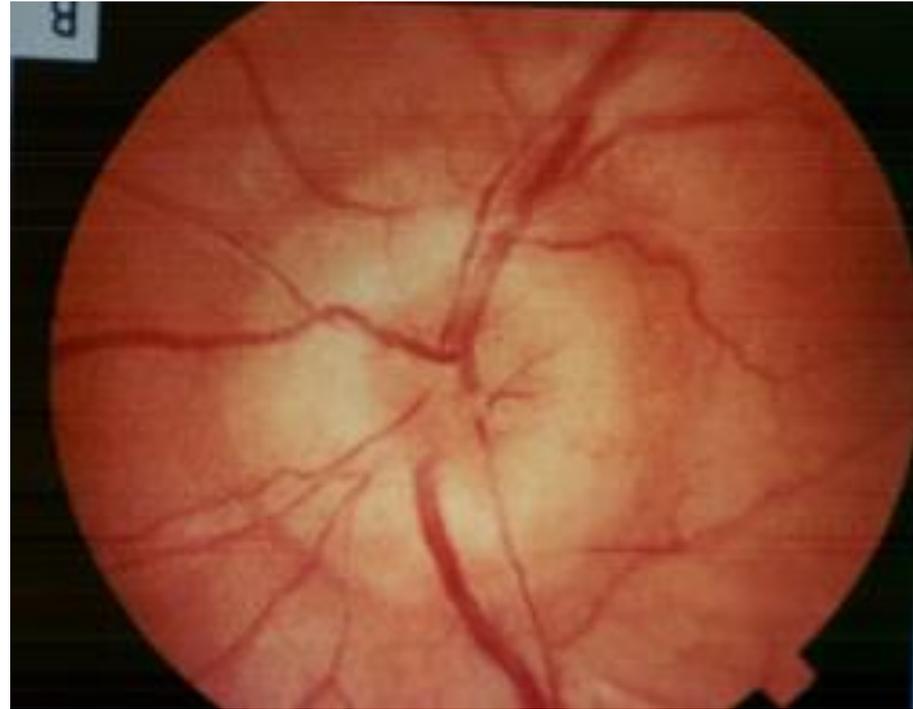

retinitis pigmentosa



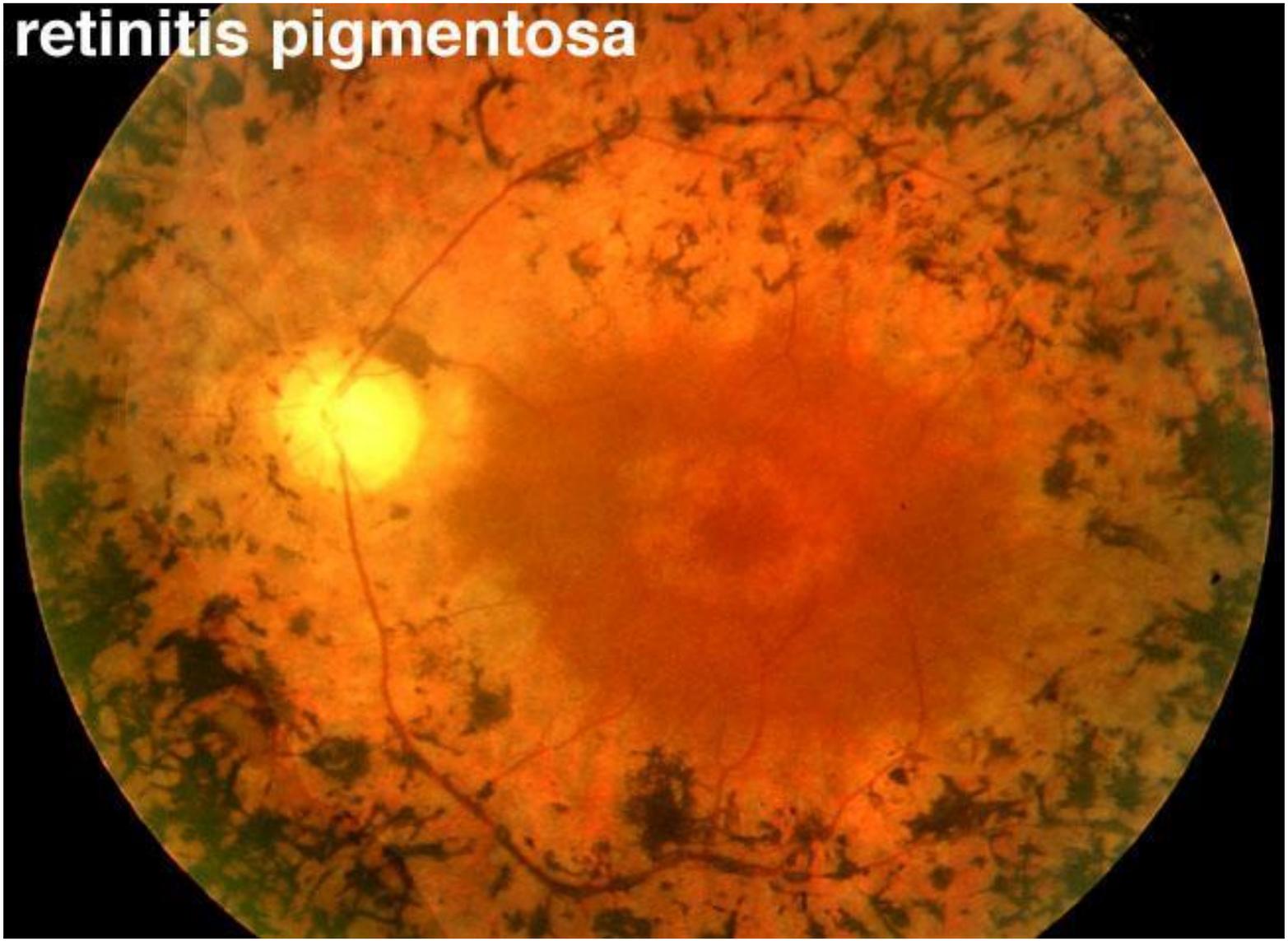

A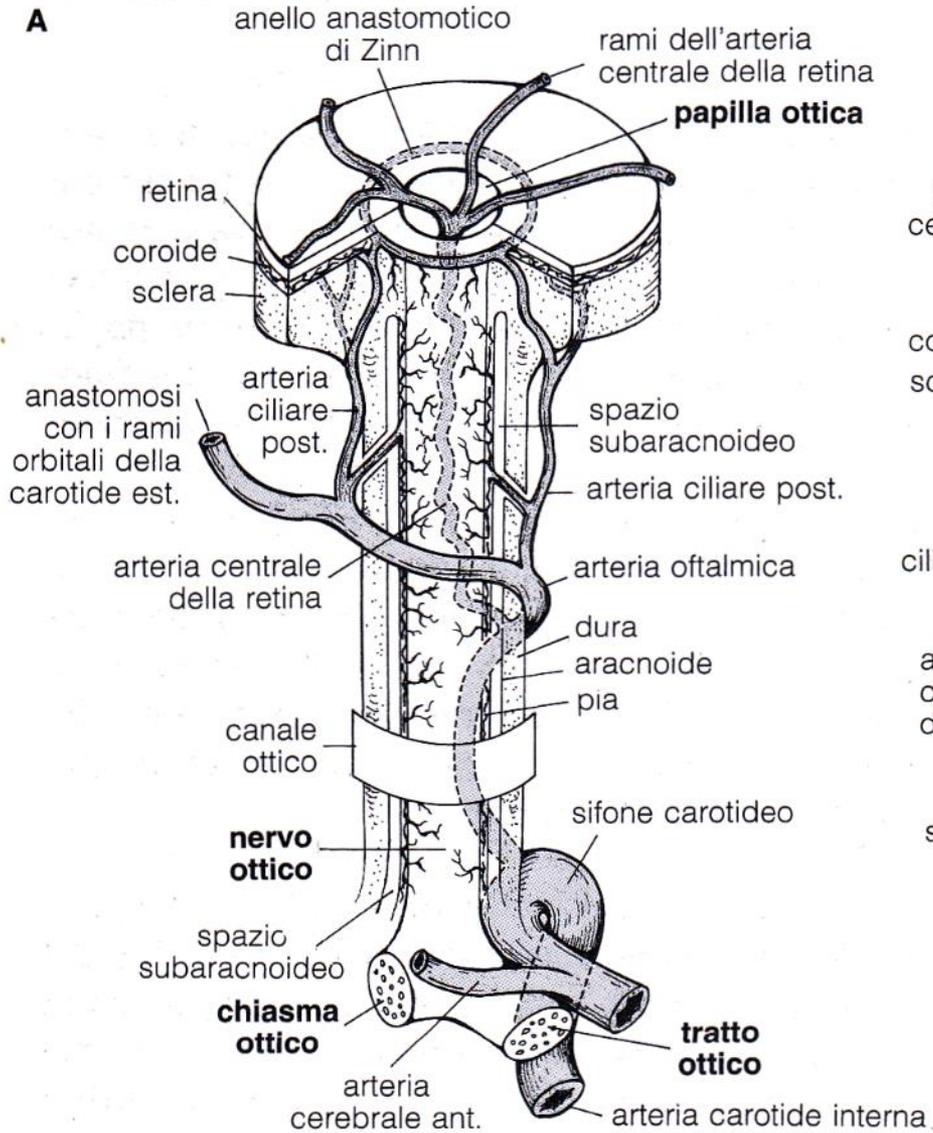 **B**

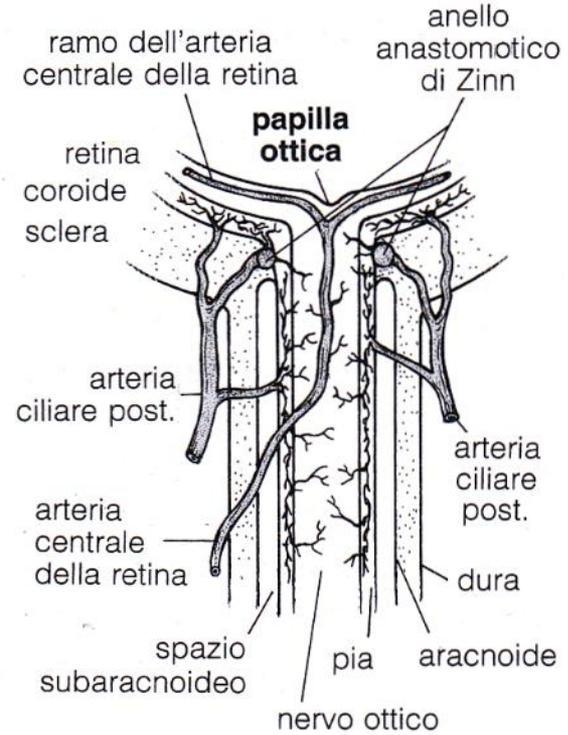

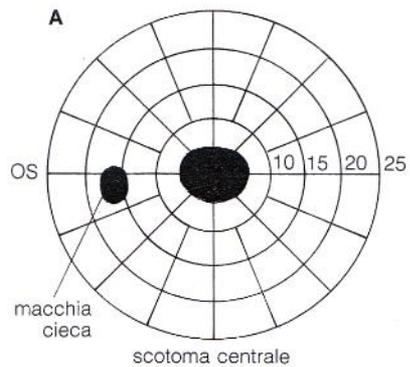

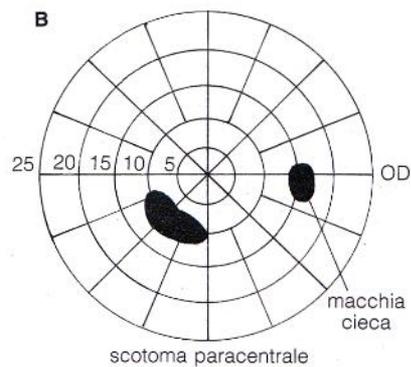

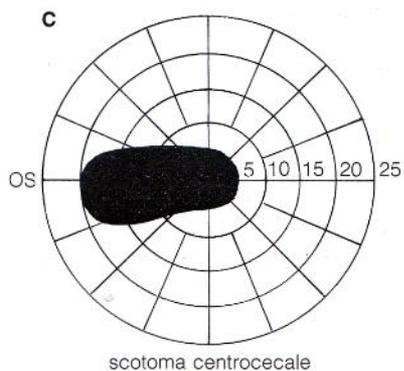

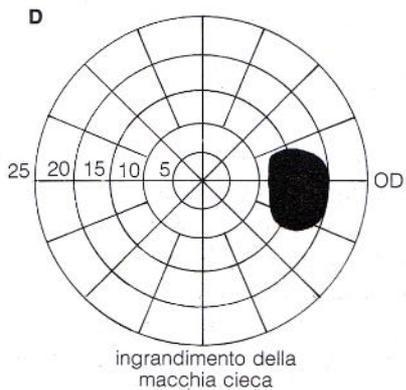

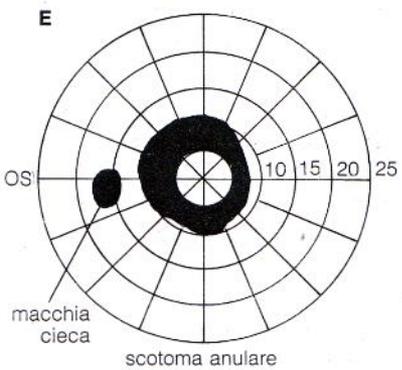

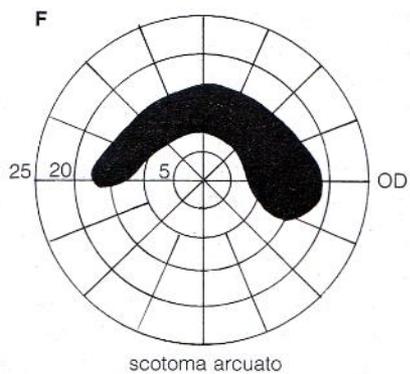

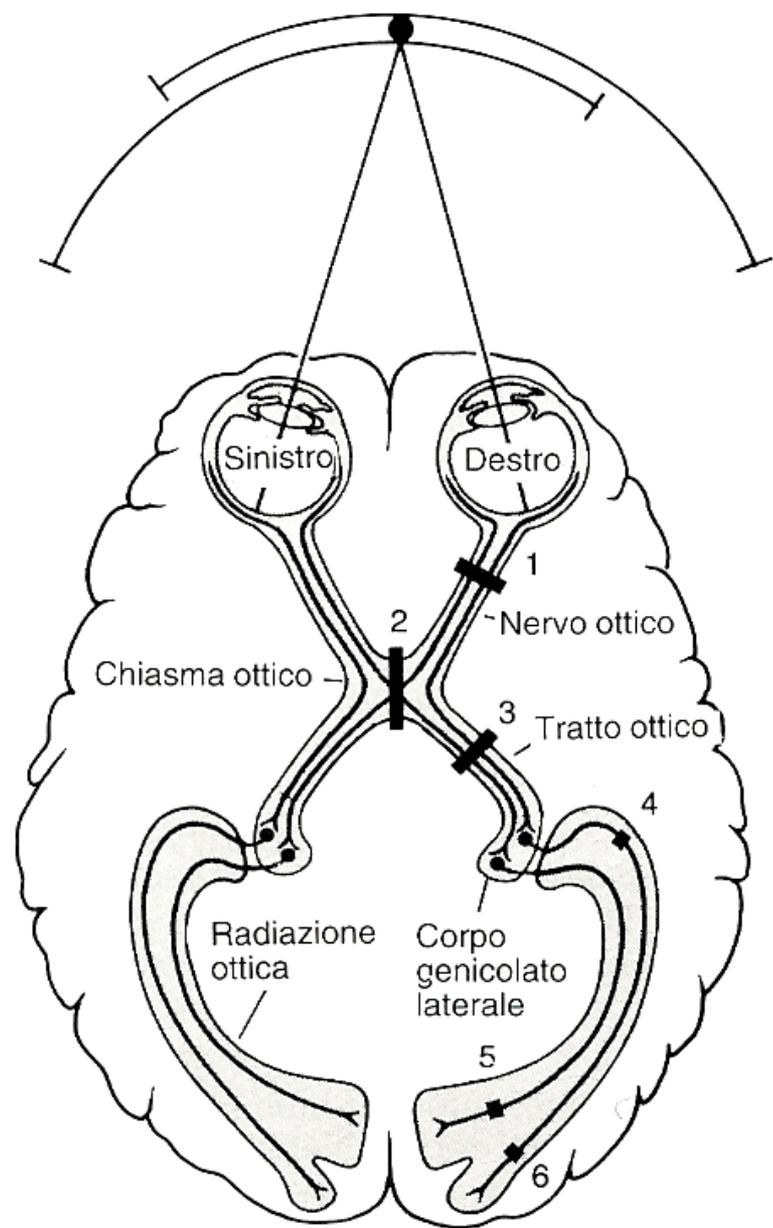

Alterazione
del campo visivo

Occhio sinistro Occhio destro





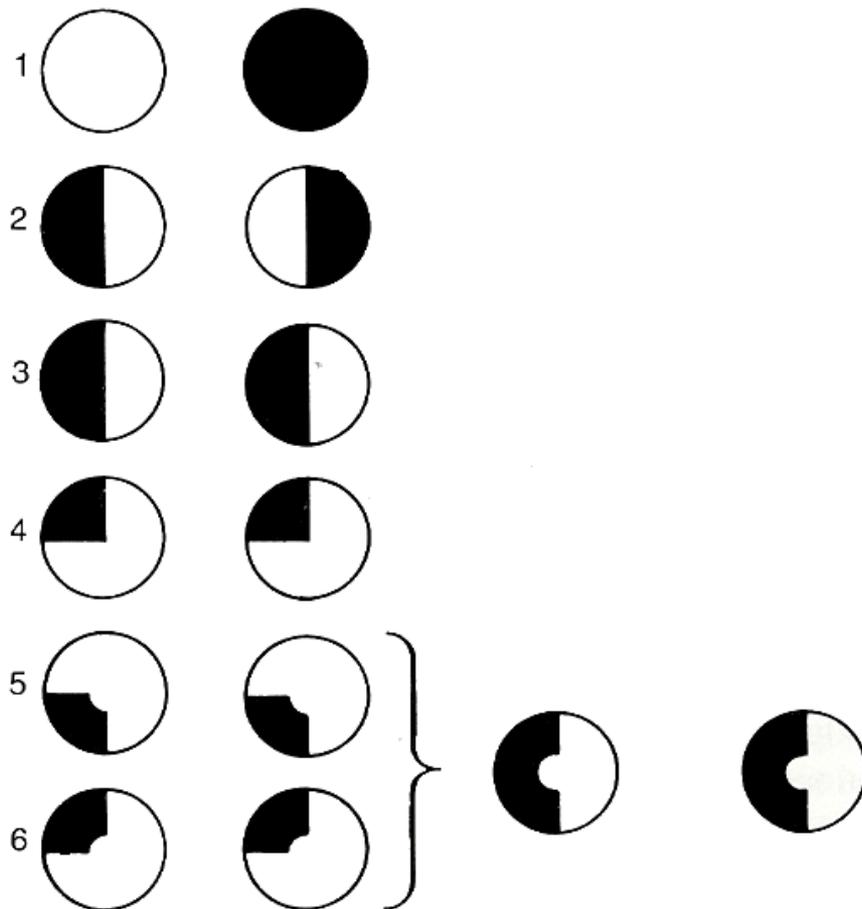

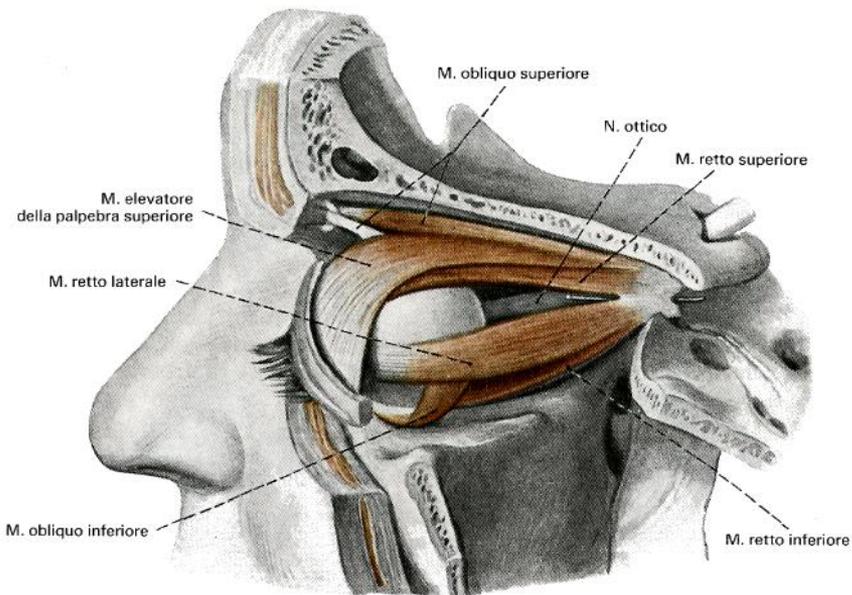

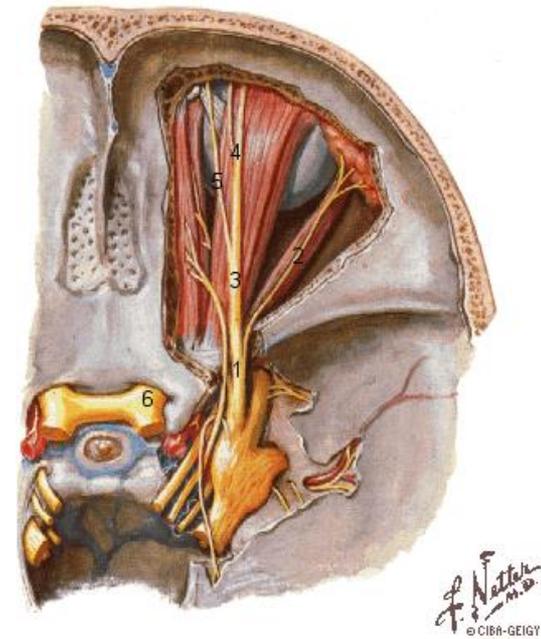

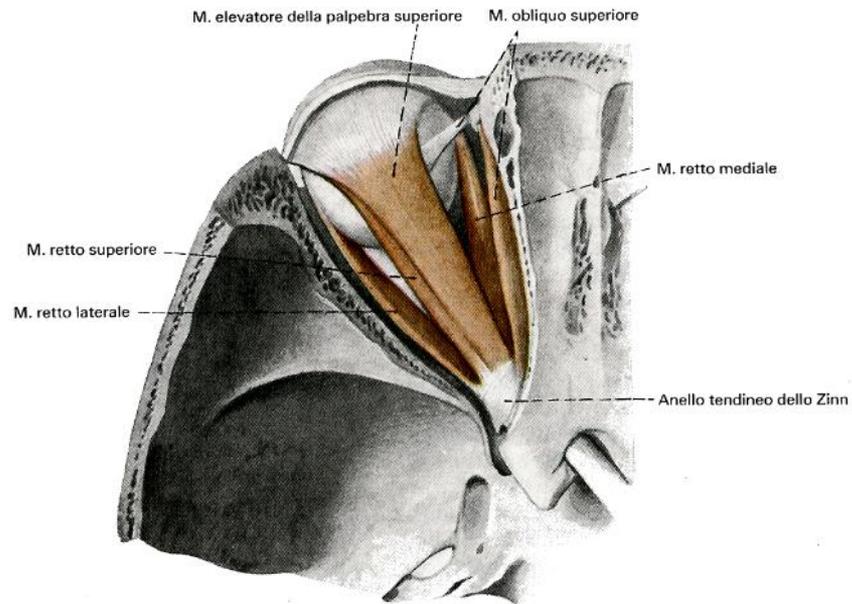

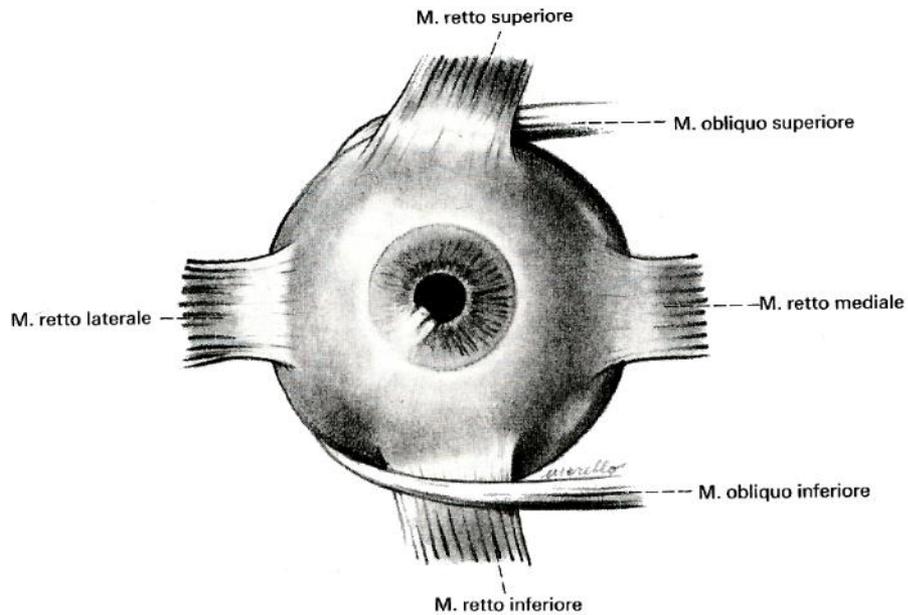

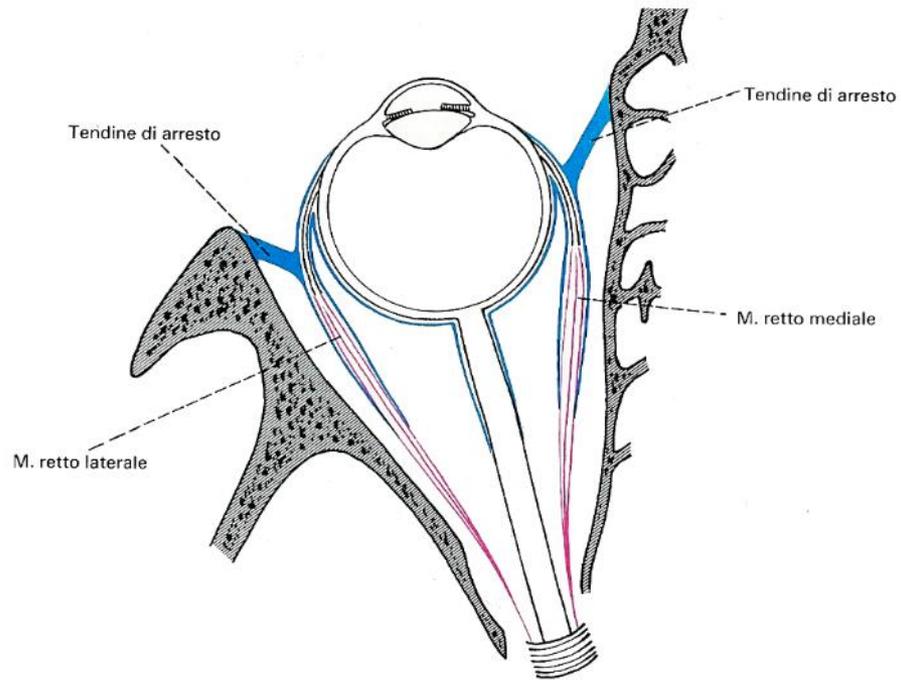

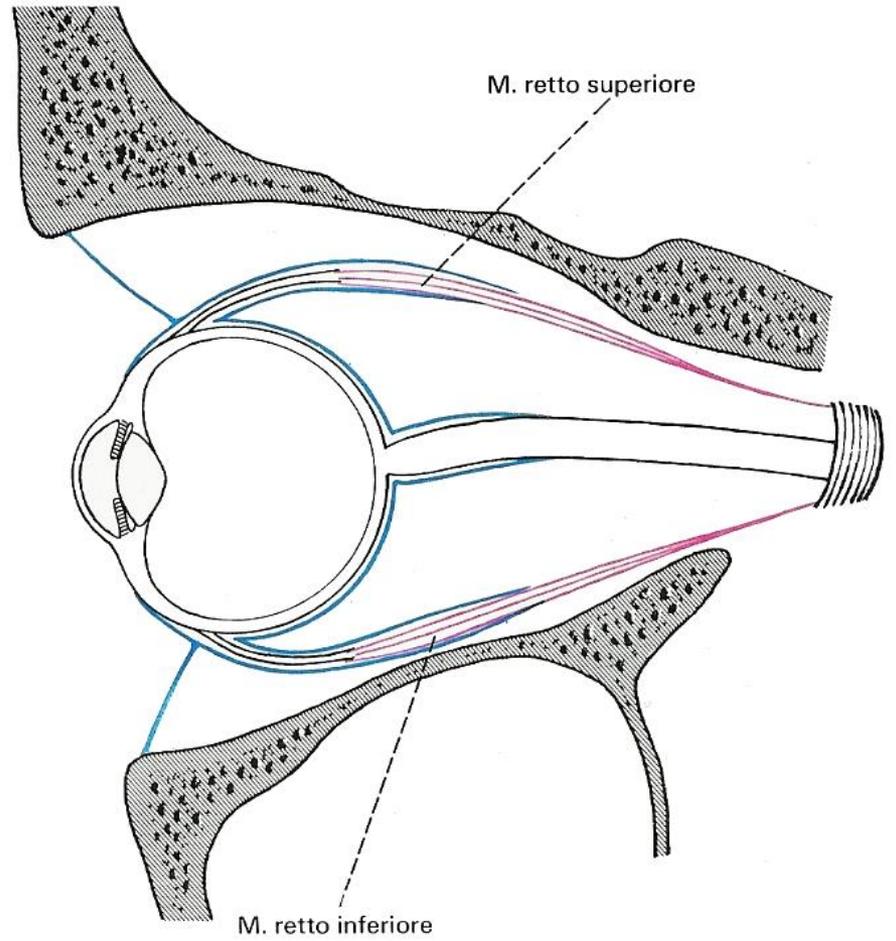

occhio destro

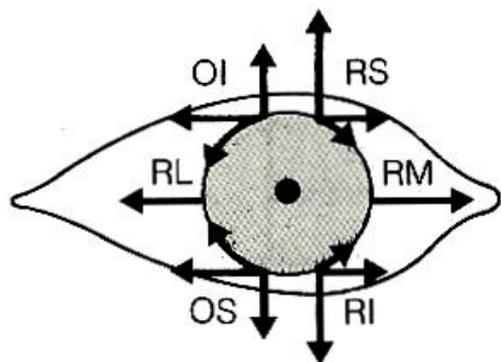

A

occhio sinistro

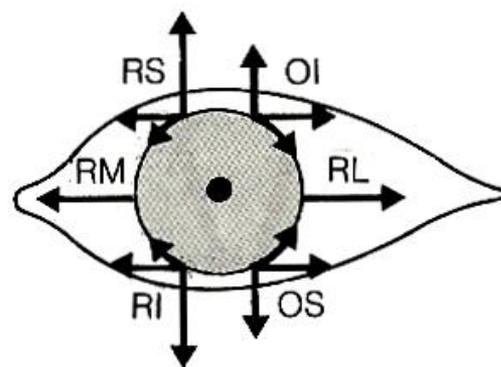

B



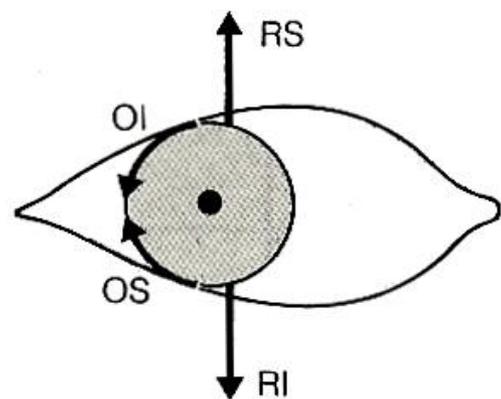

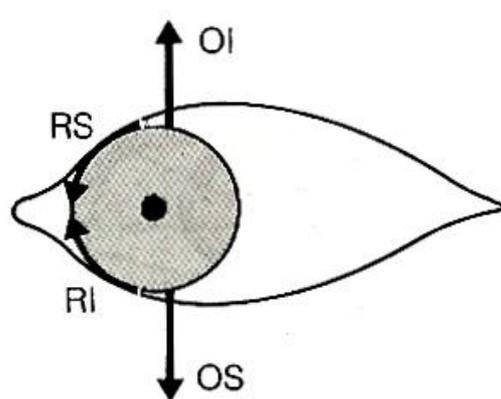

C





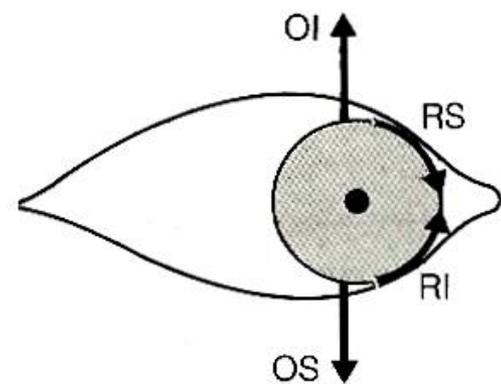

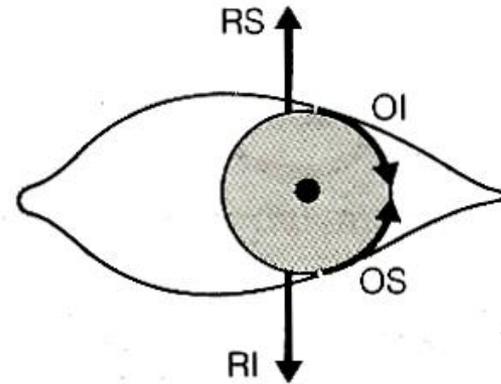

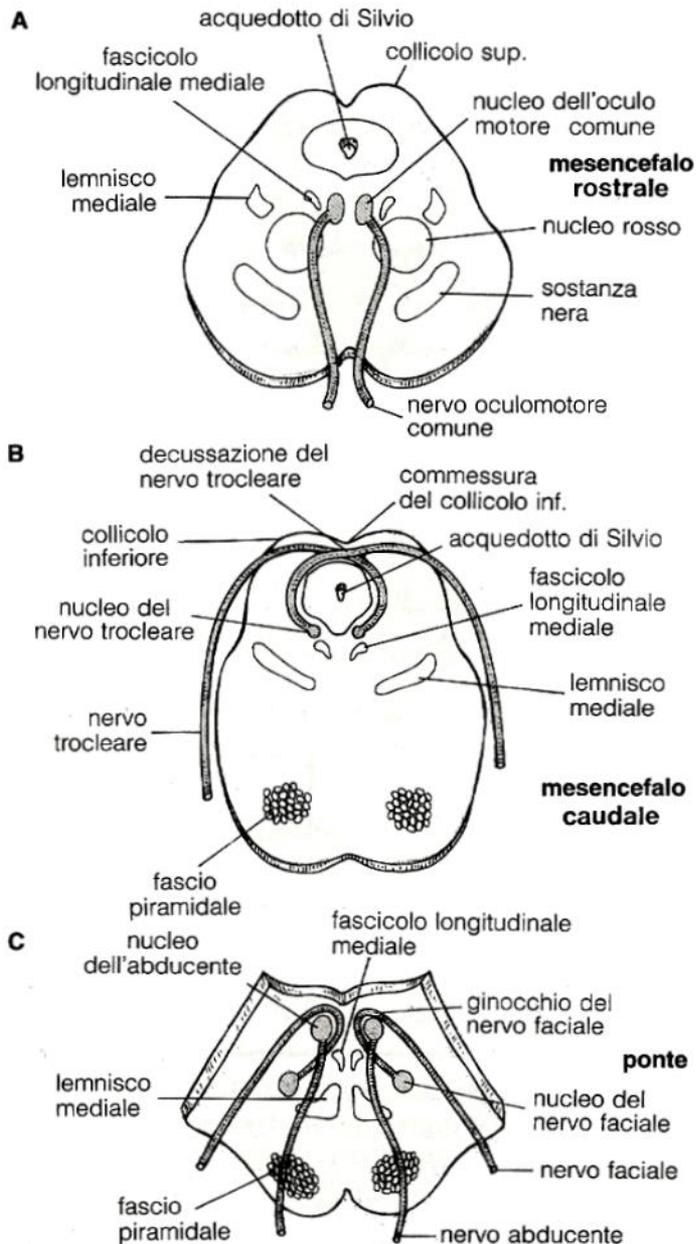

III nervo cranico: innerva i muscoli retto mediale, retto superiore, retto inferiore, obliquo inferiore. Porta inoltre le fibre per il muscolo elevatore della palpebra e le fibre effettrici viscerali per l'innervazione intrinseca del bulbo oculare.

IV nervo cranico: innerva il muscolo obliquo superiore.

VI nervo cranico: innerva il muscolo retto laterale.

